

**Statistical shape model of the talus bone morphology
A comparison between impinged and nonimpinged ankles**

Arbabi, Saeed; Seevinck, Peter; Weinans, Harrie; de, Pim A.; Sturkenboom, Joran; van Hamersvelt, Robbert W.; Foppen, Wouter; Arbabi, Vahid

DOI

[10.1002/jor.25328](https://doi.org/10.1002/jor.25328)

Publication date

2022

Document Version

Final published version

Published in

Journal of Orthopaedic Research

Citation (APA)

Arbabi, S., Seevinck, P., Weinans, H., de, P. A., Sturkenboom, J., van Hamersvelt, R. W., Foppen, W., & Arbabi, V. (2022). Statistical shape model of the talus bone morphology: A comparison between impinged and nonimpinged ankles. *Journal of Orthopaedic Research*, 41(1), 183-195.
<https://doi.org/10.1002/jor.25328>

Important note

To cite this publication, please use the final published version (if applicable).
Please check the document version above.

Copyright

Other than for strictly personal use, it is not permitted to download, forward or distribute the text or part of it, without the consent of the author(s) and/or copyright holder(s), unless the work is under an open content license such as Creative Commons.

Takedown policy

Please contact us and provide details if you believe this document breaches copyrights.
We will remove access to the work immediately and investigate your claim.

RESEARCH ARTICLE

Statistical shape model of the talus bone morphology: A comparison between impinged and nonimpinged ankles

Saeed Arbabi^{1,2}   | Peter Seevinck^{1,3} | Harrie Weinans^{2,4} | Pim A. de Jong⁵ |
Joran Sturkenboom⁶ | Robbert W. van Hamersvelt⁵ | Wouter Foppen⁵ |
Vahid Arbabi^{2,7}

¹Image Sciences Institute, University Medical Center Utrecht, Utrecht, The Netherlands

²Department of Orthopedics, University Medical Center Utrecht, Utrecht, The Netherlands

³MRIguidance B.V., Utrecht, The Netherlands

⁴Department of Biomechanical Engineering, Delft University of Technology (TU Delft), Delft, The Netherlands

⁵Department of Radiology, University Medical Center Utrecht, Utrecht, The Netherlands

⁶Polikliniek Orthopedie, Central Military Hospital, Utrecht, The Netherlands

⁷Department of Mechanical Engineering, Faculty of Engineering, Orthopaedic-Biomechanics Research Group, Birjand, Iran

Correspondence

Saeed Arbabi, Department of Orthopedics, Image Sciences Institute, University Medical Center Utrecht, Utrecht University, Heidelberglaan 100, Utrecht 3508 GA, The Netherlands.
Email: s.arbabi@umcutrecht.nl

Funding information

EU's H2020 research and innovation programme Marie S. Curie cofund RESCUE grant agreement No, Grant/Award Number: 801540

Abstract

Diagnosis of ankle impingement is performed primarily by clinical examination, whereas medical imaging is used for severity staging and treatment guidance. The association of impingement symptoms with regional three-dimensional (3D) bone shape variations visible in medical images has not been systematically explored, nor do we know the type and magnitude of this relation. In this cross-sectional case-control study, we hypothesized that 3D talus bone shape could be used to quantitatively formulate the discriminating shape variations between ankles with impingement from ankles without impingement, and we aimed to characterize and quantify these variations. We used statistical shape modeling (SSM) methods to determine the most prevalent modes of shape variations that discriminate between the impinged and nonimpinged ankles. Results of the compactness and parallel analysis test on the statistical shape model identify 8 prominent shape modes of variations (MoVs) representing approximately 78% of the total 3D variations in the population of shapes, among which two modes captured discriminating features between impinged and nonimpinged ankles (p value of 0.023 and 0.042). Visual inspection confirms that these two shape modes, capturing abnormalities in the anterior and posterior parts of talus, represent the two main bony risk factors in anterior and posterior ankle impingement. In conclusion, in this research using SSM we have identified shape MoVs that were found to correlate significantly with bony ankle impingement. We also illustrated potential guidance from SSMs for surgical planning.

KEYWORDS

ankle impingement, CT scan, shape modes of variation, statistical shape model

1 | INTRODUCTION

Ankle impingement syndrome can be described as abnormal entrapment or contact of structures in anterior or posterior areas of ankle joint during dorsiflexion or plantarflexion of the foot and can cause pain, stiffness, and limited range of motion.¹⁻³ Based on pathoanatomic features developing ankle impingement, it is divided into bony ankle impingement (also known as ankle impingement exostosis^{4,5}) and soft tissue ankle impingement.^{6,7} The mechanisms that create obstruction and give rise to pain in both anterior and posterior bony ankle impingements are driven by abnormalities in the morphology of ankle bones, mainly osteophytes (bone spurs) in the tibia and talus.^{6,8,9}

In the anterior bony ankle impingement, the pain occurs during dorsiflexion of the foot, when osteophytes on the talar neck or distal tibia entrap the soft tissues in the anterior part of the ankle joint or when these osteophytes undergo irritation because they collide with each other or receive an external force.^{2,10} In posterior bony ankle impingement, on the other hand, obstruction and pain happen when during plantarflexion of the foot some soft tissues get squeezed in the area between the tibial rim or calcaneus and the bony excess of the posterior side of talus, including os trigonum and Steida's process, or when an action like a plantarflexion or an external force affects the posterior process of the talus.^{2,9,11} Diagnosis of bony ankle impingement is focused on the size and location of these bony processes or osteophytes.^{2,10} In addition surgical treatments of ankle impingement aim to resect these osteophytes and bony excesses to improve functionality and relieve pain.^{6,12} Therefore, having a good understanding of the morphology of these bony abnormalities is vital for severity detection as well as preoperative planning of bony ankle impingement.

In clinical examinations, simple palpation may provide detection of prominent osteophytes or bony excess, but it engages a high rate of false-negative results.^{2,13} This necessitates further support from medical imaging modalities like radiography and computed tomography (CT).² Radiographs, while useful for diagnosis of bony ankle impingement, provide a reduced understanding of bone anatomy due to their two-dimensional (2D) nature and also might not always be sufficient for the assessment of bone abnormalities in their standard views due to the overlapping phenomenon of tibia and talus.^{2,14} CT scans, by comparison, allow us to render the image in three dimensions (3D), restrict the visibility to only bones, look at bones from any angle, and so CT scans can help clearly distinguish osteophytes in bony ankle impingement.^{10,15} Classification systems have been proposed for bony ankle impingement that work mainly based on the location and size of bone spurs in talus and tibia using radiographs.^{6,12} Quantification of specific visible bone shape abnormalities are also usually performed by means of some predefined measures. Berberian and colleagues documented size measurements of tibial and talar osteophytes on plain radiographs and axial CT images of nine anterior ankle impingement patients.⁷ A more recent study documented the coordinate location and size of the osteophytes from the cadaveric talus and tibia of a population with bony ankle impingement syndrome.⁸

Diagnosis and quantification using above methods is focused on predefined categories and measures,^{16,17} hence these

measurements call for substantial manual work, are prone to errors and also provide a limited description of total bone anatomy, ignoring minor morphological variations that are difficult to capture but might play an important role.^{18,19} This motivates the use of more automated and exhaustive quantification methods that can take into account the whole 3D anatomy of the bone instead of a set of limited predefined measures.

Using statistical shape modeling (SSM), a sophisticated technique that facilitates grouping and characterization of coincident shape variants into a set of discrete components,²⁰ it is possible to quantitatively describe the total morphology of bones.²¹⁻²⁴ An SSM describes all variations in shape that are present in the study population, so it can extract and quantify bony shape variations that potentially give rise to impingement.

Surgical treatment planning of bony ankle impingement also can benefit from SSMs, by gaining insights into the area and the amount of osteophytes that might need resection. Inadequate resection or overcorrection of osteophytes have been discussed as factors causing surgery inefficiency, the need for revision surgery, and painful debilitating reactions.^{15,25-27} Branca and co-authors²⁸ clarified the results of arthroscopic treatment of anterior ankle impingement and reported that in patients with more severe ankle impingement there were more cases of osteophyte recurrence following the surgery, probably as a result of under-resection of talar or tibial osteophytes and degeneration.¹⁵ Evaluation of the area for resection is sometimes based on predefined measurements or idealized assumptions about the bone shape.^{15,29} Frigg and co-authors described a surgical procedure of posterior ankle impingement. They measured the preoperative size of talus os trigonum and posterior talar process from radiograph by assuming it as the bony area lying posteriorly outside the talar circle in radiographs. They evidenced several painful stress reactions after surgery.^{27,30} SSMs, in contrast, can be applied to extract the bone morphology and estimate the normal bone shape for a specific patient without idealized assumptions about underlying geometry.²⁶ SSMs have also been recently investigated for talus implant design in surgeries like total ankle replacement.¹⁹

According to a very recent systematic review there is no published research comparing the imaging finding of people diagnosed with ankle impingement to asymptomatic people.³¹ In this study we used SSM on 3D reconstructions of talus bones from CT images to quantitatively formulate the discriminating talus bone shape variations of a group of patients with bony ankle impingement from a non-impinged control group. Finding such discriminating imaging features can be useful in quantitative diagnosis of bony ankle impingement. We have also illustrated possibility of SSMs assisting surgeons in preoperative planning of bony ankle impingement.

2 | METHODS

The main steps involved in this cross-sectional case-control study for the generation of 3D SSM of the talus are presented in Figure 1. This workflow of generating SSM includes the following steps:³²

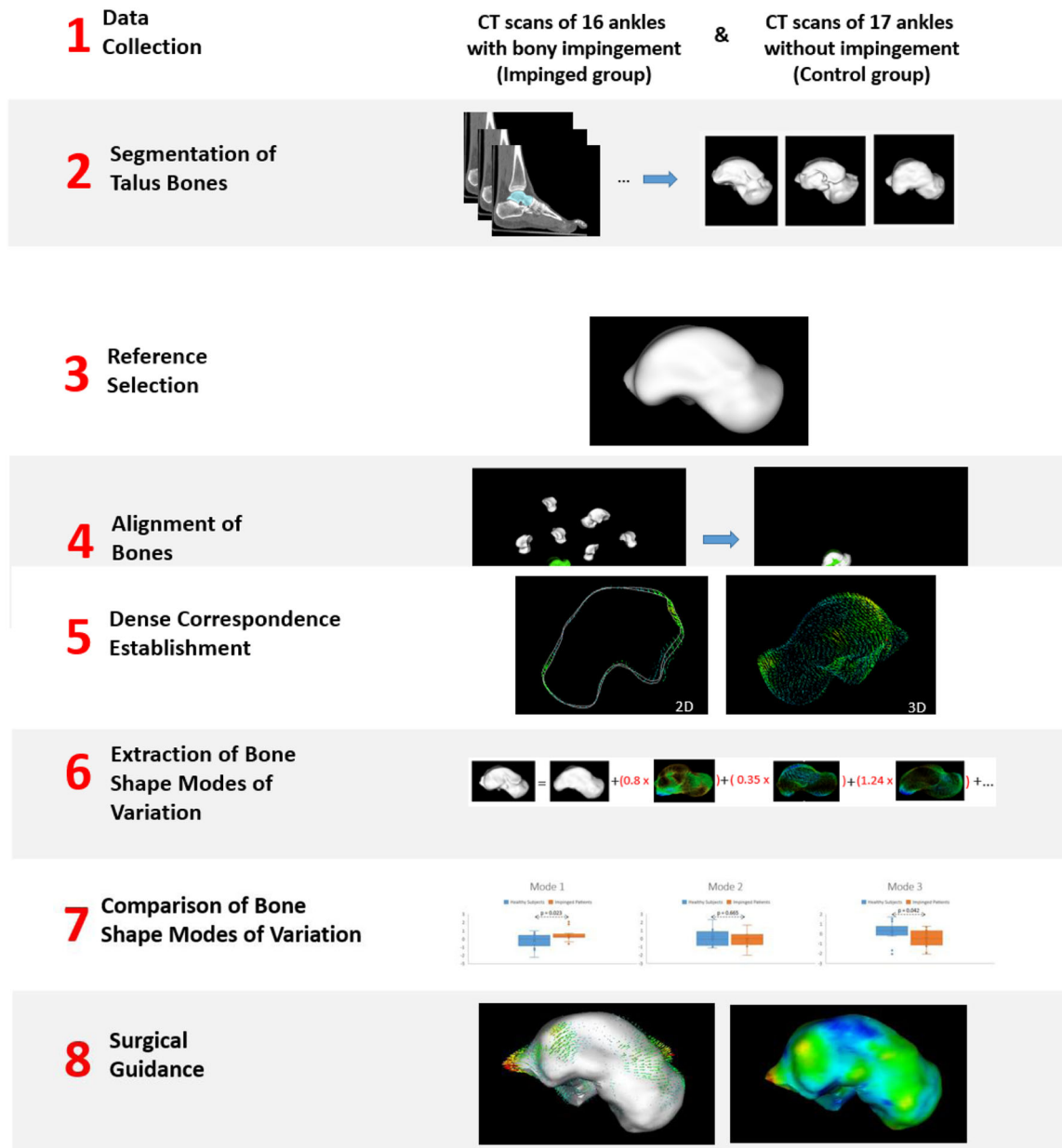

FIGURE 1 pipeline of the study to compare the impinged and nonimpinged groups by the most prominent modes of shape variations and illustrate usage of SSM for surgical guidance. Details of each step are described in the following sections. SSM, statistical shape modeling

data collection, segmentation of bones, reference selection, alignment of bones, dense correspondence establishment, extraction of the bone shape modes of variations (MoVs). After generating the SSM, statistical comparison of the shape MoVs between the two groups of subjects and finally SSM sampling and fitting for the purpose of surgical guidance is done.

For the SSM generation steps, we have used an open-source library in the Scala programming language, developed for SSM and model-based image analysis called Scalismo. Scalismo uses Gaussian Process models (GP) for modelling shape variations.³³

2.1 | Data collection

In total, 33 ankle CT scans were included, all from University Medical Center Utrecht (Utrecht, The Netherlands). The control group ($N = 17$) were collected from patients who had undergone CT scanning due to unrelated medical reasons (i.e., vascular indications), and each image was evaluated by a trained medical doctor to make sure there's no signs of moderate or severe ankle OA,³⁴ including obvious or severe osteophyte formation, spurring with impingement, and deformity of the bone. The impingement cases ($N = 16$) were collected from CIRCLE 2 study. Patients in this

group presented with clinical suspicion and imaging diagnosis of ankle impingement, followed by intra-operative evidence of posterior or anterior bony ankle impingement mainly caused by talus bone. Surgery reports contained information about the diagnoses, region and type of impingement, together with information about the performed surgery and in some cases the measured size of the excised osteophytes. In 12 of 16 impingement group ankles, anterior bony impingement was observed. Posterior bony impingement was reported in 6 ankles of the impingement group.

CT images were acquired using Philips iCT scanner (Philips Medical Systems). The acquisition parameters for control group were: tube voltage of 120 kVp, effective dose of 150 mAs and slice thickness of 1 mm. Tomographic reconstructions were made with a field of view covering both legs, a slice thickness of 0.7 mm and a matrix size of 512×512 pixels. The iDose reconstruction algorithm was used. Voxel size was $0.98 \times 0.98 \times 0.70$ mm in the control group. Voxel size for impingement group was $0.98 \times 0.98 \times 0.45$ mm.

2.2 | Segmentation of bones

Using the commercial segmentation software (Mimics 20; Materialise), talus bones have been segmented in three dimensions from each CT scan. Some of the steps in semi-automatic segmentation are thresholding, labeling bones, region growing, filling holes inside segmentation masks and smoothing, among others. Using the same software, triangulated bone surfaces were extracted from the segmentation results. Next, triangulated bone surfaces of segmentations got exported as volumetric meshes. As the dataset used in this study was a mixture of left and right side ankles, right side ankles were mirrored in the sagittal plane. The dataset consists of 33 bone surface shapes, including 16 talus shapes with impingement diagnosis and 17 control talus shapes with no impingement diagnosed. In later steps SSM of talus bones will be generated from this set of 33 training shapes.

2.3 | Reference selection

To capture the shape variations, in the process of SSM generation (Figure 1), first a “reference” shape is defined, to which all the other shapes of the training set will be registered. In case the reference is one of the training shapes, the SSM may become biased to that specific shape. To avoid such bias, an iterative method³⁵ is used to generate a shape that can act as an objective reference. In this method one of the shapes has been used as the reference in the first step, and then the shape modelling pipeline is undergone. The mean of the generated shape model is used as the reference for the next step. This process has been performed until there is no significant change in the generated talus mean (less than 0.01 mm).

2.4 | Alignment of bones to the reference

In order to capture the true anatomical shape variations inside the shape population, it's necessary to eliminate the non-anatomical variations in the training set. Hence, all variations that are the effect of rigid body rotations or translations as well as size differences among bones should be eliminated as much as possible. This process is called alignment.

In this process, for a list of landmarks placed on all shapes, the best transformation $T(X)$ parameters that can transform the reference landmarks (Ω_{ref}) to each target shape landmarks (Ω_{target}) are found using a least square estimation method in,³⁶ which leads to an aligned dataset of shapes.

$$T(X) : \Omega_{ref} \rightarrow \Omega_{target} \quad (1)$$

For this study, first, 6 anatomical landmarks (Figure 2) have been manually placed on each talus at lateral tubercle, medial tubercle, lateral and medial aspect of talar dome, lateral process, and head. Then the landmark alignment step is undergone to generate a rough alignment of all the bones to reference. Without this first landmark alignment step, chances are that the next step alignment gets trapped into local minimum.

In the second round of alignment, 1000 points are taken uniformly from the surface of each talus shape as landmarks, and used to improve the previously achieved alignment.

2.5 | Correspondence establishment

Setting up correspondence between points of the reference shape and each target shape one by one such that the morphology of the target shape can be described in terms of the reference, is called the correspondence establishment problem.^{37,38} The goal is to find a deformation field from a space of deformation fields, which map each point of reference to its corresponding point on target surface:

$$u^* = \arg \min_{u \in F} D[\Gamma_R, \Gamma_T, u] + \mu R(u) \quad (2)$$

where Γ_R is the reference, Γ_T is the target surface, u is a spatial transform that maps points from surface Γ_R to homologous points on Γ_T from a space of deformations, F . In this equation the D is a similarity measure and R is a regularizer.³⁷

In this study, a shape model fitting method³⁷ is implemented using Scalismo, in which admissible deformations are modelled as a GP, then a

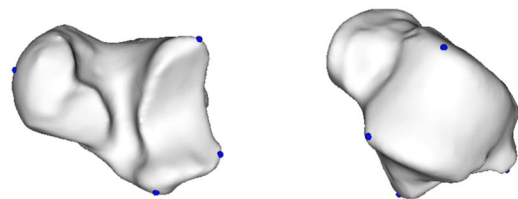

FIGURE 2 Surface of a talus shape from training set with six landmarks used for alignment

low-rank approximation is computed, and the correspondence establishment problem is formulated as a parametric optimization problem.

2.6 | Extraction of bone shape MoVs

The covariance matrix of the data vectors containing the ordered coordinates of the corresponding points is established across all talus shapes. Principal component analysis was then performed on the covariance function, resulting in the shape MoVs with the direction of change.

New sample or existing talar shape (x) can be represented, using the mean shape of the talus ($\bar{x}$) and a weighted sum for MoVs of the talus (Φ) and their corresponding coefficient, representing the magnitude of the MoV for that specific shape given by the vector b (Equation (3)), as shown in step 5 of Figure 1:

$$x = \bar{x} + \sum_{s=1}^M b_s \phi_s \quad (3)$$

Where the b values describe the contributions of the first c modes of shape variation to the bone shape x . In other words, a shape parameter (e.g., b_1) for a given mode of shape variation (e.g., Φ_1) describes how far a shape x is away from the mean shape $\bar{x}$ in the specified direction of Φ_1 . For the tests in the following sections we sampled the shape model to create new shapes or estimate shape parameters for an existing shape as in Equation (3).

2.7 | Comparison of bone shapes between groups

While the mean talus shape, $\bar{x}$, and the MoV, Φ , are identical by definition for all taluses of the training set regardless of their group (patients with impingement vs. controls), the shape parameters

(i.e., b values in formula 3) are different. Therefore, the shape parameters for the nonspurious modes of shape variations (suggested by parallel analysis) were compared between the two groups using a t test and thereafter p values were reported to identify the most distinguishing shape modes between groups. For this comparison, we used results from compactness test (explained in the next section) to select the most significant MoVs. We also used Horn's parallel analysis^{39,40} as a more objective way to identify the number of significant (nonspurious) PCA modes of shape variations, to include in later analysis. This method compares the eigenvalues of the training shapes with eigenvalues from a random dataset of the same size and distribution of training set to identify the number of MoVs that capture true variations than noise.

2.8 | Evaluating performance of model

To evaluate the quality of generated shape model, four well-known shape model evaluations tests have been performed.^{41–44} Generality test evaluates how well the constructed shape model can represent an unseen shape of the same class as the training set. Specificity test on the other hand, assesses if any generated shape of the model belongs to the same class as the training set. Compactness test of the shape model by measuring the amount of variability that the model captures within each MoV tries to capture how compact the SSM can be. We have also used a test as discussed by Van de Giessen et al.^{21,42,44} to evaluate if the number of used shapes is sufficient for creating an accurate shape model for the purpose of this study.

Algorithm of these tests are depicted in Table 1 in terms of pseudo code. The reconstruction error or distance between two shapes is calculated using mean of absolute value of distances between all the pairs of corresponding points on two surfaces as shown by Styner et al.⁴¹

TABLE 1 Tests evaluating the performance of model

Generality	Specificity
1- For each sample x_i in dataset 1.1- take x_i out as the test sample 1.2- generate shape model using all other samples 1.3- reconstruct x_i using the first M shape modes of model ($1 \leq M \leq \text{rank of model}$) and call reconstructed shape $x'_i(M)$ 1.4- calculate distance between x_i and $x'_i(M)$ 2- average the distances to calculate $G(M)$ $G(M) = \frac{1}{N} \sum_{i=1}^N D(x_i, x'_i(M))^2$	1- Repeat this experiment for M between 1 and rank of the model 1.1- sample a new shape using the first M shape modes of the model ($1 \leq M \leq \text{rank of model}$) and call it $x'_i(M)$ 1.2- calculate distance of $x'_i(M)$ 1.3- to all shapes in the dataset and call the closest shape x_i 2- average the distance to calculate $S(M)$ $S(M) = \frac{1}{k} \sum_{i=1}^k D(x'_i(M), x_i)$
Compactness	Sufficiency of number of shapes
1- for each shape mode M of the model ($1 \leq M \leq \text{rank of model}$) 1.1- calculate the sum of variance by first M eigenvalues λ_M $C(M) = \frac{1}{\sum \lambda} \sum_{i=1}^M \lambda_i$	1- for N less than or equal the total number of shapes repeat this experiment 1.1- generate shape model using $N-1$ training shapes, and leave one out 1.2- reconstruct the left out shapes using the generated model 1.3- calculate the reconstruction error 2- average the reconstruction errors

2.9 | Surgical guidance

In this step, we create an SSM from the group of control talus bones to capture the overall shape variations of nonimpinged taluses in samples. By fitting this control group SSM to a talus bone from impingement group and representing it as a distance color map we will assess if this could facilitate for the purpose of illustrative and quantitative surgical planning.

2.10 | Web-based interactive shape model visualization tool

In order for the readers of the paper to easily interact with the generated shape model and readily manipulate the modes of shape variations, as well as interactively generate new shapes of the population of talus bones and download them, we've also made a web-based tool accessible on [<https://www.isi.uu.nl/research/software/webssm/>]. Using this tool, it's possible to view the shape model of ankle impingement on the Internet without the reader need to install any software. This tool is also openly available. The general implementation steps of this tool is shown in Figure 3.

The MoVs from the last generated shape model are extracted, and our web-based tool by reading in those MoVs regenerates the points on the surfaces of talus bones as the mean of the shape model. By interacting with the range tools, user can manipulate the value of different shape modes. In Figure 3 the steps involved in creating the web-based tool are as depicted. The tool also makes it possible for the user to download the *stl* files of synthetic shapes that she

generates and also to get csv files containing the shape model parameters.

In the implementation of this tool, we've made extensive use of the Javascript, Python and Scala programming languages, and especially Node.js, VTK.js, Flask and Scalismo libraries.

3 | RESULTS

Following the steps in the methods section we generated the SSM from the group of 33 talus shapes as training set. In the reference selection process, distance between the two consecutive means was changing less than 0.01 mm at around 0.16 mm. The average distance of the shapes from the mean of the generated SSM was 0.62 (± 0.1) mm, in terms of mean and standard deviation.

3.1 | Model evaluation

The result of applying the four model evaluations is illustrated in Figure 4.

Generality test results show the improvement of shape reconstruction accuracy with increasing the number of shape modes. After around 18 shape MoVs, the surface reconstruction error reaches below 0.57 mm which is basically the average resolution of the CT images, while including at least 95% of data variance. The compactness test shows the amount of data variance and cumulative variance captured in the model, by increasing the number of principle components. In compactness chart we also depicted the eigenvalues for simulated dataset from Scree plot of parallel analysis.

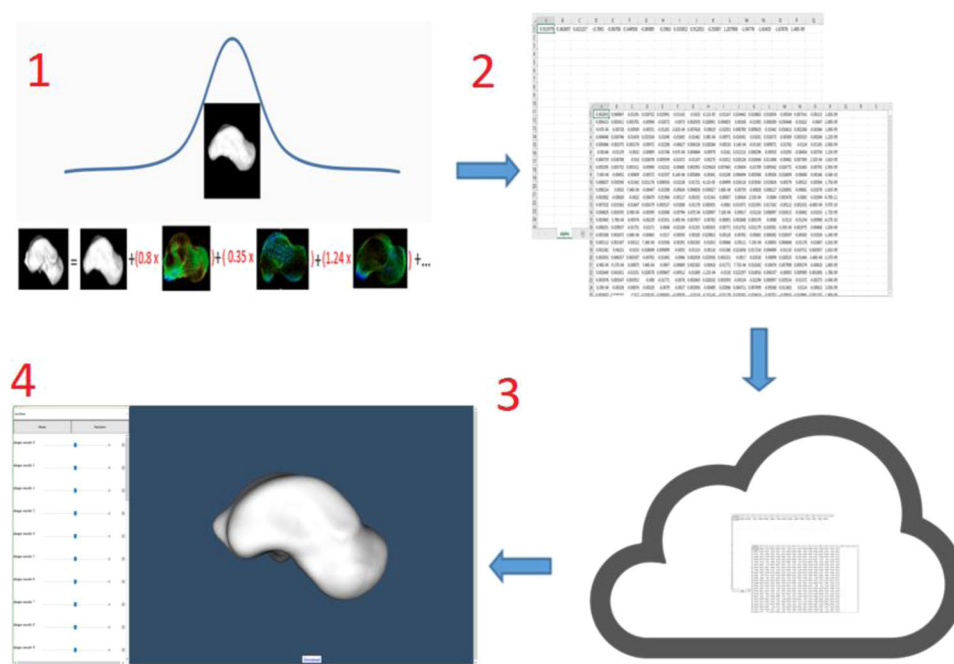

FIGURE 3 Basic architecture of the WebSSM¹: Parameters of the shape model generated from a population of shapes are ²extracted into CSV files. ³CSV files are read in the backend of the web app, which serves it for ⁴the client that is using the app from her web browser. SSM, statistical shape modeling

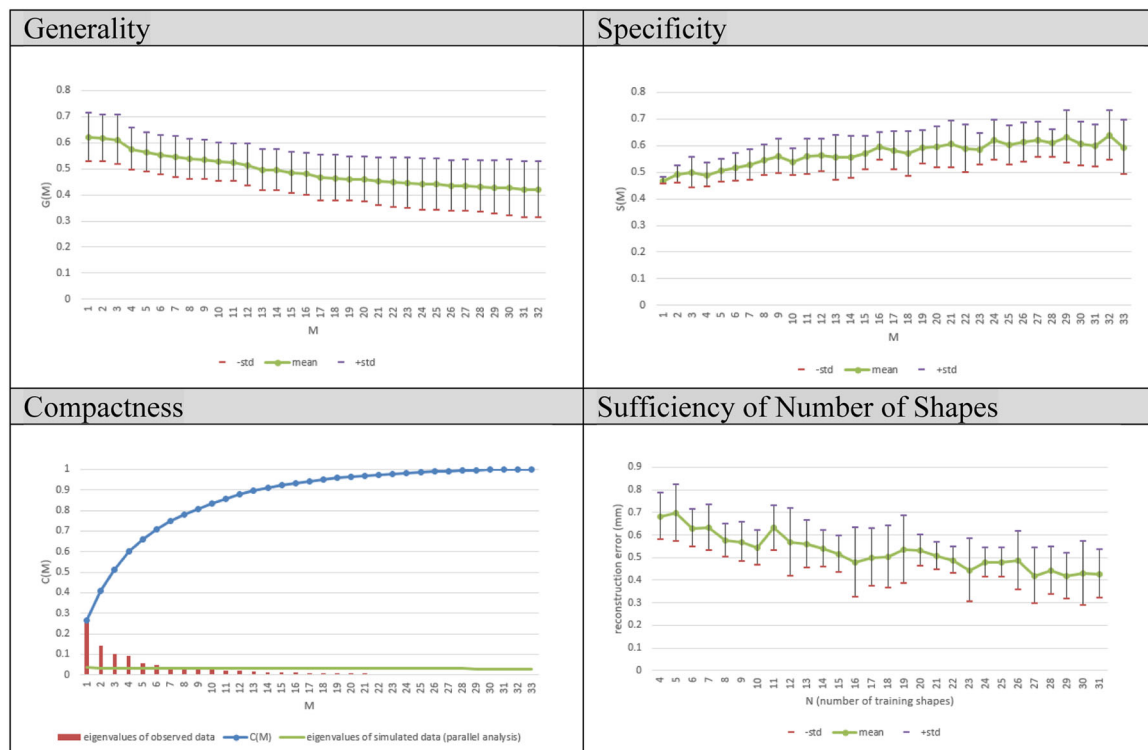

FIGURE 4 SSM evaluation results. High-low lines show the mean and standard deviation of cross-validation or repetitions of test. SSM, statistical shape modeling

According to parallel analysis the number of significant shape modes to retain for later analysis is 8, since for all modes above mode 8 the variance taken by randomized data is more than the variance taken by real data. The model specificity shows a value of $0.57 (\pm 0.04)$. The results of the test for sufficiency of training set size, show that as the number of training shapes increased the SSM of talus could more accurately describe the shape of bones that were not included in the training set. The mean estimation error is below average voxel size of the images (0.57 mm) towards the end of the curve (using more than 30 shapes). We can conclude that the amount of training shapes in our database seems sufficient to represent the population described by the model.

3.2 | Study of shape modes

3.2.1 | General bone dominant shape variations

As shown in Section 3.1, the results of parallel analysis suggests the first 8 shape modes to be the most nonspurious shape MoVs according to their eigenvalues. These 8 shape modes capture around 78% of total shape variations. The amount of shape variations captured by each of this set along with the p values of t test examining the discrimination of the specific shape mode between the control and impingement group of bones is shown in Table 2.

As Table 2 shows, the most prominent shape modes that distinguish between the groups of control and impingement are

shape Modes 1 and 3. Shape Mode 8 also shows a lower p value, but it is only responsible for 3% of the whole variations in the population of shapes. For the rest of the analysis we focus on the two discriminating shape modes.

3.2.2 | Physical interpretation of bone shape variations

The two prominent shape modes (Modes 1 and 3), explained the following changes (Figure 5):

- Mode 1: Variations mainly in posterior part and also in anteromedial part of the talus
- Mode 3: Variations mainly in the anteromedial process of the talus

3.2.3 | Comparison of bone shape variations between nonimpinged and impinged groups

Hypothesis testing between the two groups of nonimpinged and impinged groups with the null hypothesis of “the distribution of this shape mode is not significantly different between the two groups,” is depicted in Figure 6 with p values. For shape Modes 1 and 3 a significant difference was found (p value of 0.023 and 0.042), which rejects the null hypothesis. Visual analysis of shapes agrees with this finding.

TABLE 2 Eigen values for the first 8 MoVs, taken from compactness test, along with *p* values of *t* test

	Mode 1	Mode 2	Mode 3	Mode 4	Mode 5	Mode 6	Mode 7	Mode 8
Eigenvalue	26%	14%	10%	9%	5%	4%	3%	3%
<i>p</i> value	0.023	0.666	0.042	0.688	0.240	0.463	0.954	0.078

Abbreviation: MoV, modes of variation.

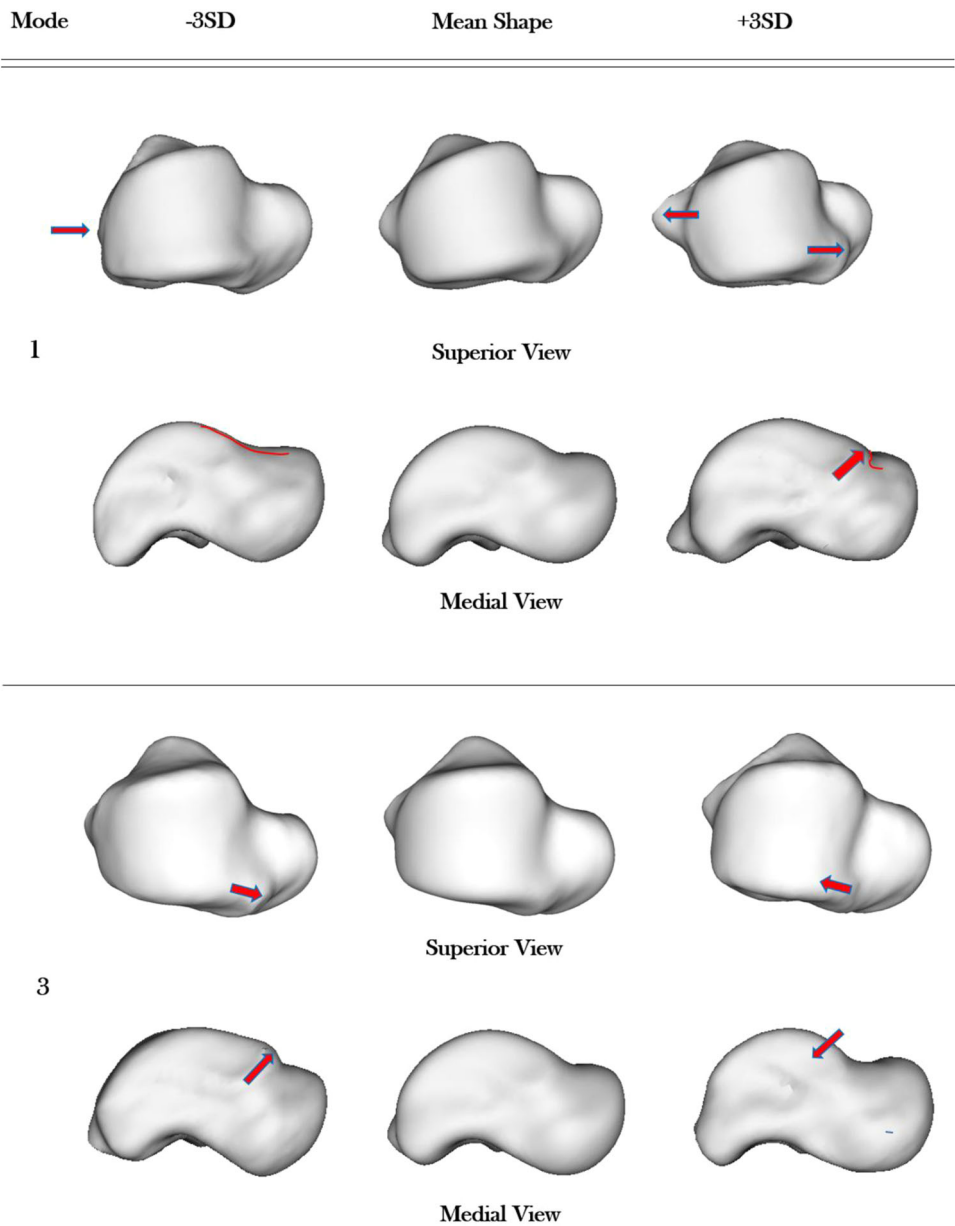

FIGURE 5 Visual description of bone shape variations for the first and third shape modes of variation. Red arrows show the areas that are mainly affected in each MoV. Red curves also are placed to better visualize the areas of changes between 3 SD distances from mean. MoV, modes of variation

The shape of the impinged taluses deviated from the mean talus shape in the positive direction of the Mode 1 and negative direction of Mode 3.

Visual analysis of the extracted modes of shape variations showed that positive deviations from the mean in shape Mode 1,

demonstrates bone abnormalities mainly in posterior os trigonum and steida's process of the talus. This shape mode also shows appearance of anterior talar osteophytes. These two boney excesses as discussed in the introduction can cause the compression of structures, pain and impingement in the posterior and anterior parts of the talus bone

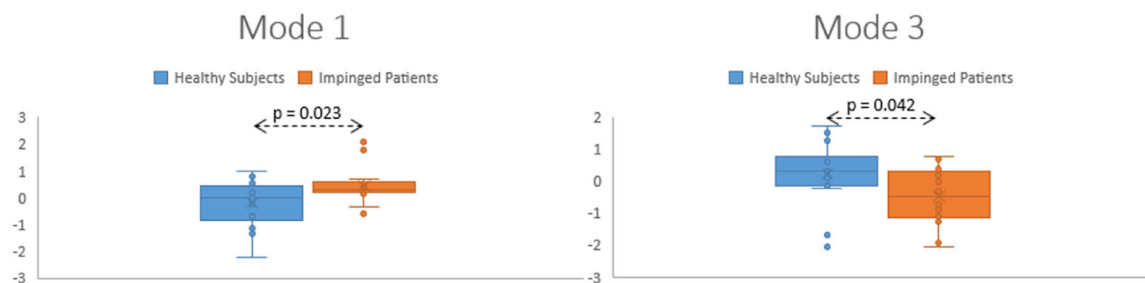

FIGURE 6 Plots showing the distribution of MoV 1 and 3, each separated by the groups of control (blue) and impinged subjects (orange). Box and whiskers represent the median and interquartile range for each MoV of the two groups. Vertical axis is standard deviation. MoV, modes of variation

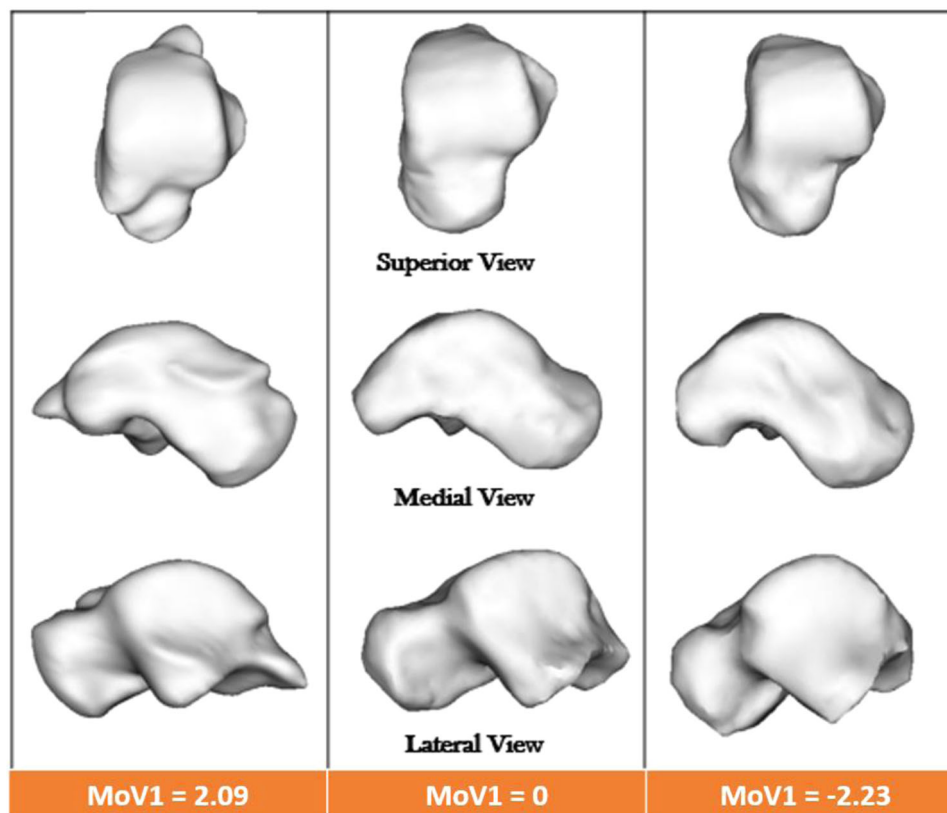

FIGURE 7 Talus bone of three subjects in this study: middle, subject whose value for coefficient of first MoV is the closest to the mean talus, right: a shape from control group, and left, shape from impingement group. MoV, modes of variation

respectively, which is a key factor that can give rise to impingement. Examples of 3 talus bone shapes of the population in this study, with shape Mode 1 around -3 standard deviation, 0 and $+3$ standard deviation from the mean shape are illustrated in Figure 7.

The other prominent observation was in shape Mode 3. In this shape mode while the talus of the nonimpinged controls deviated positively from the mean talus shape, those of the impingement patients had negative deviations (Figure 8). In the impingement group, the anterior process of the talus bone shows some form of a bony excessive. On the contrary, the healthy subjects had less anterior bony extension and were showing more smooth anterior

parts i.e., positive deviation from the mean talus shape Mode 3, in Figure 8).

3.3 | Surgical planning

Figure 9 shows one shape of the impingement group and its corresponding shape generated by fitting the SSM of the control group to this shape.

A color map of distance between a shape of impinged group from its fit of the control group SSM, is also illustrated in Figure 10.

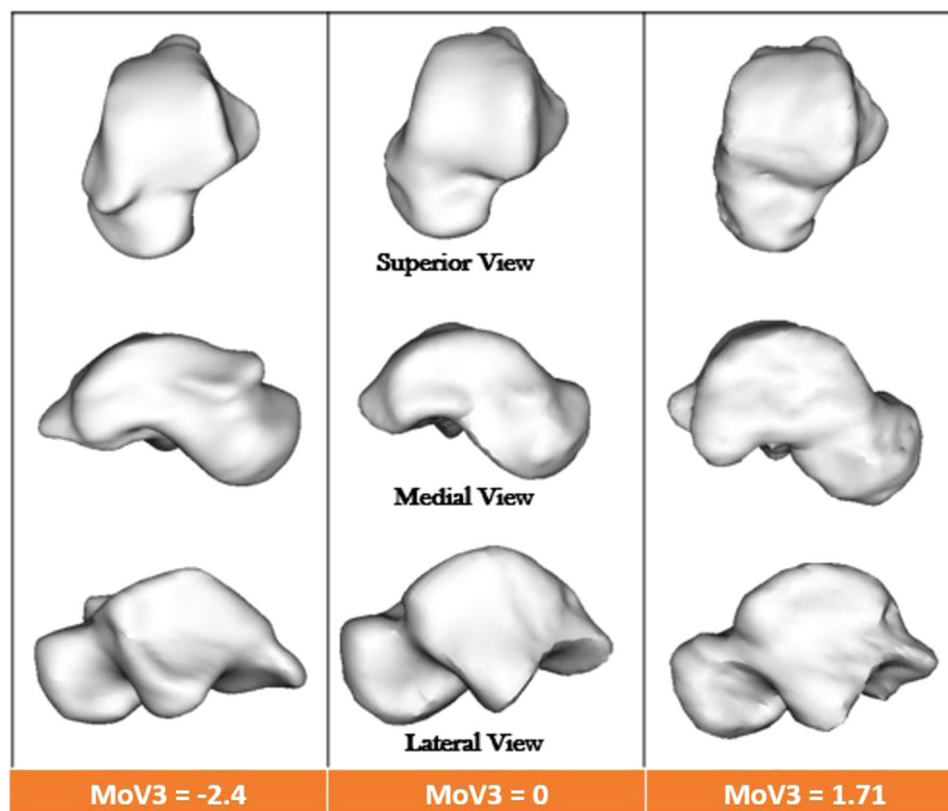

FIGURE 8 Talus bone of three subjects in this study: middle, shape whose value for the third MoV coefficient is the closest to the mean talus shape, right: a control shape, left: a impingement patient

FIGURE 9 left: a single talus from the impingement group, right: the shape generated by fitting the control group SSM to the abovementioned impinged shape. SSM, statistical shape modeling

As Figure 10 depicts, the areas colored in red by color map or deformation field are a potential site for debridement during surgery.

4 | DISCUSSION

In this study, a 3D Statistical Shape Model was generated to compare the shape of the talus bone between a group of patients with ankle impingement syndrome and a group of nonimpinged controls. This also made it possible to quantitatively describe the complex 3D geometry of talus bone in terms of modes of shape variations and to identify the shape modes that show significant correlation to increased risk of ankle impingement in the population. We also illustrated how making an SSM of a group of healthy bones can be used to quantify disease severity and surgical planning.

We evaluated the generality, specificity and compactness of the SSM. We also evaluated the effect of training set size on the accuracy of the generated model. The trend in the evaluation results is in agreement with previous studies. Recently Goparaju and co-authors⁴⁵ systematically evaluated three widely used and state of the art SSM generation tools on 4 different anatomies and documented the results of compactness, generality and specificity. The trend in our study matches with pattern of results they reported for femur data. Also the generality results reported by Heitz and co-workers⁴⁶ is in agreement with our generality test. Audenaert et al.⁴² recently published a statistical shape model of the talus bone for the purpose of sexual dimorphism and asymmetry. The specificity of their SSM has been reported as $0.63 (\pm 0.08)$ mm which is in agreement with our SSM specificity of $0.57 (\pm 0.04)$ mm, both around average voxel sizes (0.6 mm in that study and 0.57 mm in our study). They also reported the result of test for sufficiency of training set size. In their study after including around 30 shapes in the training set, the reconstruction error remains below average voxel size (0.6 mm), which is in complete agreement with our results of sufficiency test showing that after around 30 shapes the reconstruction error limits bellow average voxel size (0.57 mm). The results of their accuracy test shows that after using 27 shape modes their SSM could capture 95% of total variance and reach a minimal and clinically relevant submillimeter (average image resolution size). Our talus SSM could reach the same level after 18 shape modes, as depicted in our generality test. The first prominent shape mode in their shape model captures the effect of size of shapes since this

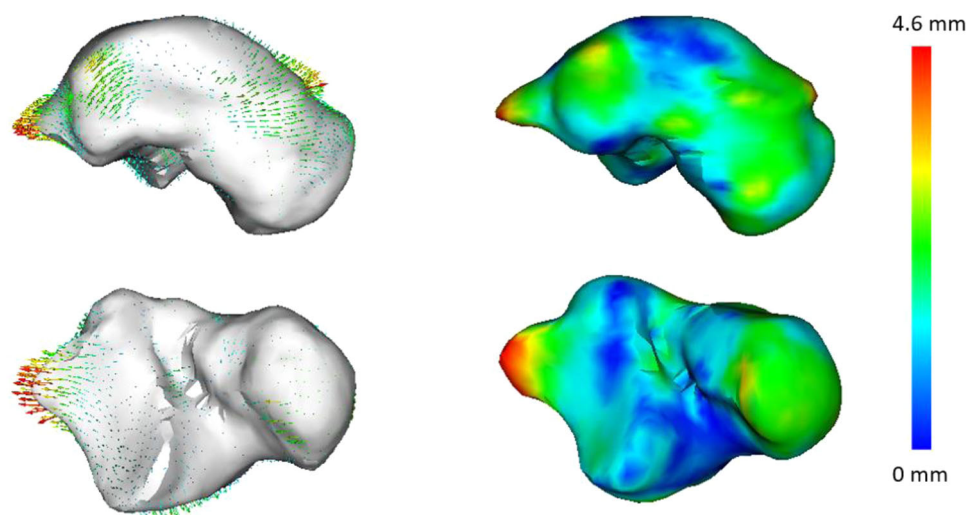

FIGURE 10 left: shown as surface in white is bone shape generated by fitting SSM of control group to the bone of one impingement patient. The arrows of deformation field show the direction and amount of distance from each point of the fit to its corresponding point on the impingement shape. Right: the color plot on the surface of the impingement shape showing the same concept of distance between control group SSM fit and the impingement talus. SSM, statistical shape modeling

has been one aim of their study to capture the effect of size, yet as in our study we were not interested in the effect of size, we had a scaling step as mentioned in the alignment phase taking size out of our model. That explains why we don't have a principle component with a prominent eigenvalue showing the size differences.

SSM provided us a means to quantitatively describe the total morphology of talus bones and use it to capture discriminating features between impingement and control groups instead of relying on a set of predefined measures that impose substantial error-prone manual work. The investigated effect of Modes 1 and 3 shows the captured anatomical differences between the two groups. This study showed a good correlation between findings as described in pre surgical reports and statistical analysis based on imaging. These two bony excess areas captured by shape Modes 1 and 3 as discussed in the introduction can cause the compression of structures, pain and impingement in the posterior and anterior parts of the talus bone respectively, which is a key factor that can give rise to impingement. As noted in the materials section, 12 out of 16 patients had anterior ankle impingement, while only 6 were suffering from posterior ankle impingement. This could explain why two prominent shape Modes (1 and 3) both are showing variations in anterior region of talus process while just one shape Mode (1) has been capturing the posterior parts of ankle mostly affected. This study is a first step showing the feasibility of SSM in evaluation of shape variations that are associated with clinical bony ankle impingement.

We also illustrated how making a SSM of a group of healthy bones can be used to quantify disease severity and surgical planning. A color map and deformation field of this produces a map elucidating the magnitude and location of bone debridement required to make the talus normal in appearance. This can help increase the accuracy of the resection surgery and avoid over- or under-correction of bone.

Limitations of our study warrant discussion. First, because of the inclusion criteria we used for the control group, by excluding cases of moderate or severe ankle OA based on Cohen's method, there exists some risks that control group subjects have had a subtle form of bony ankle impingement. Another limitation was that SSM was not applied to the tibia. Although the radiographic diagnosis was mainly pointing to the talus bone of the cases, yet because of the reciprocal mechanisms of bony ankle impingement, this will be interesting for future studies to consider both shape modes of talus and tibia and run mechanical simulations that can take range of motion of the joint under consideration.

As another limitation of the study, because of the difference between voxel sizes of the input images, there is a slight risk of missing tiny details of the anatomy in the images with bigger voxel sizes.

The small sample size is one other limitation in this study. Although we have used evaluation metrics to assess if the available number of training shapes are sufficient in terms of generality and specificity, a larger patient group might provide slightly different statistical outcomes or shed light on deviations not captured in our small dataset. As another limitation of the study, although the surgery reports distinguished between anterior and posterior indications, no separate analyses based on the region of bony impingement was performed because of the small number of posterior impingement cases in our study (only six patients).

Related to the fact that this is a cross-sectional study meaning that only a single CT scan was studied for each ankle, makes it impossible to study the injury mechanisms and causality of ankle impingement, as well as the progression or changes of disease through time.

Currently, the diagnostic workup of ankle impingement is based on visual analysis of 2D X-rays, which were shown to lack the reliability and information content to diagnose and characterize the syndrome with high sensitivity and in 3D. In this study, we provided a tool that considers the 3D shapes of the bone in a quantitative

manner, instead of only a 2D projection. In future, SSM can be used to improve diagnoses of impingement and characterization of the bone anatomy in 3D, which may aid prediction and prevention measures as well as adding to surgical planning in clinical practice.

5 | CONCLUSION

In conclusion, the current study demonstrated the feasibility of 3D SSMs to quantitatively characterize the specific 3D shape variations of talus bones, capturing of modes of shape variations that correlate with ankle impingement as objectified in surgical reports. We also demonstrated the use of SSMs for surgical planning of ankle impingement. We found that two shape modes of the talus significantly differed between the impingement and control groups. Characteristic for the identified shape modes was the presence of excessive bone shapes in the anterior and the posterior parts of the talus bone, which is in accordance with literature. These results render SSM performed on CT scans a valuable tool to assess patients to identify and characterize 3D potential bone deformations related to ankle impingement.

ACKNOWLEDGEMENT

This research received funding from the EU's H2020 research and innovation programme under Marie S. Curie cofund RESCUE Grant Agreement No. 801540.

AUTHOR CONTRIBUTIONS

Vahid Arbabi and Harrie Weinans: contributed to the study design. R.H., P.J. contributed to the data acquisition, gathering and surgical reports analysis. **Saeed Arbabi:** performed SSM generation, data processing, statistical analysis, visualizations and writing the manuscript together with **Vahid Arbabi Peter Seevinck** contributed to critical revision of the manuscript. **Wouter Foppen and Joran Sturkenboom:** contributed to critical revision of the manuscript from a clinical point of view. All authors have read and approved the final submitted manuscript.

ORCID

Saeed Arbabi   <http://orcid.org/0000-0003-0831-4015>

REFERENCES

- Hardaker Jr., WT, Margello S, Goldner L. Foot and ankle injuries in dancers. *Foot Ankle Int.* 1985;6(2):59-69. doi:10.1016/s0278-5919(20)30965-0
- Espinosa N, Fajardo-Ruiz A, Hasler A. Anterior and posterior ankle impingement. *Foot Ankle Sport Orthop.* 2017;1(32):1-577. doi:10.1007/978-3-319-15735-1
- Niek van Dijk C. Anterior and posterior ankle impingement. *Foot Ankle Clin.* 2006;11(3):663-683. doi:10.1016/j.fcl.2006.06.003
- St Pierre RK, Velazco A, Fleming LL. Impingement exostoses of the talus and fibula secondary to an inversion sprain. A case report. *Foot Ankle Int.* 1983;3(5):282-285.
- O'Donoghue DH. Impingement exostoses of the talus and tibia. *J Bone Jt Surg.* 1957;39(4):835-920.
- Van Dijk Niek C, Tol JL, Verheyen CCPM. A prospective study of prognostic factors concerning the outcome of arthroscopic surgery for anterior ankle impingement. *Am J Sports Med.* 1997;25(6):737-745. doi:10.1177/036354659702500603
- Berberian WS, Hecht PJ, Wapner KL, Diverniero R. Morphology of tibiotalar osteophytes in anterior ankle impingement. *Foot Ankle Int.* 2001;22(4):313-317. doi:10.1177/107110070102200407
- Talbot CE, Knapik DM, Miskovsky SN. Prevalence and location of bone spurs in anterior ankle impingement: a cadaveric investigation. *Clin Anat.* 2018;31(8):1144-1150. doi:10.1002/ca.23216
- Chao W, Lee W. Posterior ankle pain after ankle sprain: bony and soft tissue impingement and flexor hallucis longus (FHL) tenosynovitis. *Tech Foot Ankle Surg.* 2021;20(1):14-18. doi:10.1097/BTF.0000000000000318
- Vaseenon T, Amendola A. Update on anterior ankle impingement. *Curr Rev Musculoskelet Med.* 2012;5(2):145-150. doi:10.1007/s12178-012-9117-z
- Hedrick MR, McBryde AM No Title. *Foot Ankle Int.* 1994;15(1):2-8.
- Scranton P, Dermott J. Anterior tibiotalar spurs: a comparison of open versus arthroscopic debridement. *Foot Ankle Int.* 1992;13(3):125-129.
- Henderson I, La Valette D. Ankle impingement: combined anterior and posterior impingement syndrome of the ankle. *Foot Ankle Int.* 2004;25(9):632-638. doi:10.1177/107110070402500907
- Tol JL, Slim E, Van Soest AJ, Niek Van Dijk C. The relationship of the kicking action in soccer and anterior ankle impingement syndrome: A biomechanical analysis. *Am J Sports Med.* 2002;30(1):45-50. doi:10.1177/03635465020300012101
- Takao M, Uchio Y, Naito K, Kono T, Oae K, Ochi M. Arthroscopic treatment for anterior impingement exostosis of the ankle: application of three-dimensional computed tomography. *Foot Ankle Int.* 2004;25(2):59-62. doi:10.1177/107110070402500204
- Stagni R, Leardini A, Catani F, Cappello A. A new semi-automated measurement technique based on X-ray pictures for ankle morphometry. *J Biomech.* 2004;37(7):1113-1118. doi:10.1016/j.jbiomech.2003.11.017
- Hayes A, Tochigi Y, Saltzman CL. Ankle morphometry on 3D-CT images. *Iowa Orthop J.* 2006;26:1-4.
- Agricola R, Reijman M, Bierma-Zeinstra SMA, Verhaar JAN, Weinans H, Waarsing JH. Total hip replacement but not clinical osteoarthritis can be predicted by the shape of the hip: a prospective cohort study (CHECK). *Osteoarthr Cartil.* 2013;21(4):559-564. doi:10.1016/j.joca.2013.01.005
- Liu T, Jomha NM, Adeeb S, El-Rich M, Westover L. Investigation of the average shape and principal variations of the human talus bone using statistic shape model. *Front Bioeng Biotechnol.* 2020;8:656. doi:10.3389/fbioe.2020.00656
- Cootes TF, Taylor CJ, Cooper DH, Graham J. Training models of shape from sets of examples. Published online. 2013;2:1-2.10. doi:10.5244/c.6.2
- Tümer N, Blankevoort L, van de Giessen M, et al. Bone shape difference between control and osteochondral defect groups of the ankle joint. *Osteoarthr Cartil.* 2016;24(12):2108-2115. doi:10.1016/j.joca.2016.07.015
- Melinska AU, Romaszkiwicz P, Wagel J, Antosik B, Sasiadek M, Iskander DR. Statistical shape models of cuboid, navicular and talus bones. *J Foot Ankle Res.* 2017;10(1):6. doi:10.1186/s13047-016-0178-x
- Ambellan F, Lamecker H, von Tycowicz C, Zachow S. Statistical shape models: Understanding and mastering variation in anatomy. *Advances in Experimental Medicine and Biology.* 1156. Springer; 2019: 67-84. doi:10.1007/978-3-030-19385-0_5
- Cerveri P, Belfatto A, Manzotti A. Predicting knee joint instability using a Tibio-Femoral statistical shape model. *Front Bioeng Biotechnol.* 2020;8(April):1-12. doi:10.3389/fbioe.2020.00253

25. Murawski CD, Kennedy JG. Anteromedial impingement in the ankle joint: outcomes following arthroscopy. *Am J Sports Med.* 2010; 38(10):2017-2024. doi:10.1177/0363546510369335
26. Harris MD, Datar M, Whitaker RT, Jurrus ER, Peters CL, Anderson AE. Statistical shape modeling of cam femoroacetabular impingement. *J Orthop Res.* 2013;31(10):1620-1626. doi:10.1002/jor.22389
27. Frigg A, Studer C, Maquieira GJJ. Complications after resection of Os Trigonum or posterior talar process. *Foot Ankle Orthop.* 2016;1(1): 2473011416S0009. doi:10.1177/2473011416s00098
28. Branca A, Di Palma L, Bucca C, Visconti CS, Di Mille M. Arthroscopic treatment of anterior ankle impingement. *Foot Ankle Int.* 1997;18(7): 418-423.
29. Atkins PR, Elhabian SY, Agrawal P, et al. Quantitative comparison of cortical bone thickness using correspondence-based shape modeling in patients with cam femoroacetabular impingement. *J Orthop Res.* 2017;35(8):1743-1753. doi:10.1002/jor.23468
30. Frigg A, Maquieira G, Horisberger M. Painful stress reaction in the posterior subtalar joint after resection of os trigonum or posterior talar process. *Int Orthop.* 2017;41(8):1585-1592. doi:10.1007/s00264-017-3489-z
31. Baillie P, Mayes S, Lam J, Ferrar K, Jill C. Associations between clinical and imaging findings in posterior ankle impingement syndrome: a systematic review. *Acta radiol.* 2021; 62(4):02841851211008389.
32. Tümer N, Arbabi V, Gielis WP, et al. Three-dimensional analysis of shape variations and symmetry of the fibula, tibia, calcaneus and talus. *J Anat.* 2019;234(1):132-144. doi:10.1111/joa.12900
33. Lüthi M, Gerig T, Jud C, Vetter T. Gaussian process morphable models. *IEEE Trans Pattern Anal Mach Intell.* 2018;40(8):1860-1873. doi:10.1109/TPAMI.2017.2739743
34. Cohen MM, Vela ND, Levine JE, Barnoy EA. Validating a new computed tomography atlas for grading ankle osteoarthritis. *J Foot Ankle Surg.* 2015;54(2):207-213. doi:10.1053/j.jfas.2014.06.017
35. Clogenson M, Duff JM, Luethi M, et al. A statistical shape model of the human second cervical vertebra. *Int J Comput Assist Radiol Surg.* 2015;10(7):1097-1107. doi:10.1007/s11548-014-1121-x
36. Umeyama S. Least-squares estimation of transformation parameters between two point patterns. *IEEE Trans Pattern Anal Mach Intell.* 1991;13(4):376-380. doi:10.1109/34.88573
37. Lüthi M, Jud C, Vetter T. A unified approach to shape model fitting and non-rigid registration. *Lecture Notes in Computer Science (Including Subseries Lecture Notes in Artificial Intelligence and Lecture Notes in Bioinformatics)*. 8184. Springer Verlag; 2013:66-73. doi:10.1007/978-3-319-02267-3_9
38. Styner MA, Rajamani KT, Nolte LP, et al. Evaluation of 3D correspondence methods for model building. *Inf Process Med Imaging.* 2003;18:63-75.
39. Scott BF, David JG, Philip AR, John TP, James SF. Parallel analysis: a method for determining significant principal components. *J Veg Sci.* 1995;6(1):99-106. doi:10.2307/3236261
40. Horn JL. A rationale and test for the number of factors in factor analysis. *Psychometrika.* 1965;30(2):179-185.
41. Styner MA, Rajamani KT, Nolte LP, et al. Evaluation of 3D correspondence methods for model building. *Lect Notes Comput Sci (including Subser Lect Notes Artif Intell Lect Notes Bioinformatics)*. 2003;2732:63-75. doi:10.1007/978-3-540-45087-0_6
42. Audenaert EA, Pattyn C, Steenackers G, De Roeck J, Vandermeulen D, Claes P. Statistical shape modeling of skeletal anatomy for sex discrimination: their training size, sexual dimorphism, and asymmetry. *Front Bioeng Biotechnol.* 2019;7:302. doi:10.3389/fbioe.2019.00302
43. Wang J, Shi C. Automatic construction of statistical shape models using deformable simplex meshes with vector field convolution energy. *Biomed Eng Online.* 2017;16(1):1-19. doi:10.1186/s12938-017-0340-0
44. van de Giessen M, Foumani M, Streekstra GJ, et al. Statistical descriptions of scaphoid and lunate bone shapes. *J Biomech.* 2010; 43(8):1463-1469. doi:10.1016/j.jbiomech.2010.02.006
45. Goparaju A, Bone A, Hu N, et al. Benchmarking off-the-shelf statistical shape modeling tools in clinical applications. Published online September Accessed October 6 2020. <http://arxiv.org/abs/2009.02878>
46. Heitz G, Rohlfing T, Maurer Jr., CR. Statistical shape model generation using nonrigid deformation of a template mesh. In: Fitzpatrick JM, Reinhardt JM, eds., *Medical Imaging 2005: Image Processing*. 5747. SPIE; 2005:1411. doi:10.1117/12.594802

How to cite this article: Arbabi S, Seevinck P, Weinans H, et al. Statistical shape model of the talus bone morphology: a comparison between impinged and nonimpinged ankles. *J Orthop Res.* 2023;41:183-195. doi:10.1002/jor.25328