

Fibroblast activation protein-expression in colorectal carcinomas and implications for clinical application

Polack, Meaghan; van Pelt, Gabi W.; Crobach, Augustinus S.L.P.; de Geus-Oei, Lioe Fee; Tollenaar, Rob A.E.M.; van Krieken, J. Han J.M.; Mesker, Wilma E.

DOI

[10.1016/j.ctarc.2025.100964](https://doi.org/10.1016/j.ctarc.2025.100964)

Publication date

2025

Document Version

Final published version

Published in

Cancer Treatment and Research Communications

Citation (APA)

Polack, M., van Pelt, G. W., Crobach, A. S. L. P., de Geus-Oei, L. F., Tollenaar, R. A. E. M., van Krieken, J. H. J. M., & Mesker, W. E. (2025). Fibroblast activation protein-expression in colorectal carcinomas and implications for clinical application. *Cancer Treatment and Research Communications*, 44, Article 100964. <https://doi.org/10.1016/j.ctarc.2025.100964>

Important note

To cite this publication, please use the final published version (if applicable).
Please check the document version above.

Copyright

Other than for strictly personal use, it is not permitted to download, forward or distribute the text or part of it, without the consent of the author(s) and/or copyright holder(s), unless the work is under an open content license such as Creative Commons.

Takedown policy

Please contact us and provide details if you believe this document breaches copyrights.
We will remove access to the work immediately and investigate your claim.



ELSEVIER

Contents lists available at ScienceDirect

Cancer Treatment and Research Communications

journal homepage: www.sciencedirect.com/journal/cancer-treatment-and-research-communications

Fibroblast activation protein-expression in colorectal carcinomas and implications for clinical application

Meaghan Polack^{a, b}, Gabi W. van Pelt^{a, b}, Augustinus S.L.P. Crobach^{b, c},
Lioe-Fee de Geus-Oei^{c, d, e}, Rob A.E.M. Tollenaar^{a, b}, J.Han J.M. van Krieken^f,
Wilma E. Mesker^{a, *}

^a Department of Surgery, Leiden University Medical Center, Leiden, the Netherlands

^b Department of Pathology, Leiden University Medical Center, Leiden, the Netherlands

^c Department of Radiology, Leiden University Medical Center, Leiden, the Netherlands

^d Biomedical Photonic Imaging Group, University of Twente, Enschede, the Netherlands

^e Department of Radiation Science & Technology, Delft University of Technology, Delft, the Netherlands

^f Department of Pathology, Radboud University Medical Center, Nijmegen, the Netherlands

ARTICLE INFO

Keywords:

Fibroblast activation protein
Cancer-associated fibroblasts
Tumor-stroma ratio
Immunohistochemistry
Colorectal cancer

ABSTRACT

Background: Colorectal cancer is highly prevalent. The stromal tumour microenvironment significantly influences tumour behaviour, and cancer-associated fibroblasts (CAFs), as major component of tumour stroma, are increasingly studied. Specifically, CAF-marker fibroblast activation protein (FAP) is gaining interest as tracer for imaging using radiolabelled FAP-inhibitor (FAPI). We describe patterns of FAP-expression, and associations to intratumoural stroma amount, establishing a biological background and potential future reference to pathology assessment.

Materials and methods: Archival histological material from 125 stage-II/III CRC patients was collected. Haematoxylin-and-eosin staining was performed to determine the tumour-stroma ratio (TSR), indicating stromal percentages in primary tumours, lymph nodes (LNs) and biopsies. On immunohistochemistry stains, FAP-expression was semiquantitatively scored as little-no, heterogeneous, or moderate-high expression. Correlation of TSR and FAP-expression with Chi-square testing was assessed. Other patterns were also described, e.g. tumour epithelial FAP-expression.

Results: In total, 93 patients (40 stage-III colon [CC], 53 stage-II/III RC) were included. Correlation between 41 (44 %) stroma-high CRC (18/40 CC, 45 %; 23/53 RC, 43 %) with high FAP-expression was not significant ($P = 0.428$ CRC; $P = 0.470$ CC; $P = 0.615$ RC). The majority of CRC had any FAP-expression (78 CRC, 84 %), mostly the invasive front, and in most associated LN metastases (87 % CRC tumour-positive LN). However, FAP-expression was often heterogeneous, even staining healthy colon and lymphoid tissue.

Conclusions: CRCs and LN metastases generally express FAP, but levels vary significantly between and within tumours and have no direct correlation with TSR. Care has to be taken translating FAPI-PET/CT results with e.g. disease extent and activity, emphasizing the importance of multidisciplinary approach.

Introduction

Colorectal cancer (CRC) is a multifactorial and multifaceted disease [1]. Although the focus is increasing on prevention through life style

improvements and early detection, such as nationwide screening programs, it still remains a highly prevalent disease, accounting for nearly 2 million new cases in 2022 worldwide [2–4]. Therapeutic guidelines are mainly based on clinicopathological variables, such as extent of disease

Glossary: apCAF, antigen-presenting cancer-associated fibroblasts; CAF, cancer-associated fibroblast; CC, colon carcinoma; CRC, colorectal carcinoma; FAP, fibroblast activation protein; FAPI, fibroblast activation protein inhibitor; H&E, haematoxylin-and-eosin; iCAF, inflammatory cancer-associated fibroblasts; IHC, immunohistochemistry; LN, lymph node; LUMC, Leiden University Medical Centre; myCAF, myofibroblast-like cancer-associated fibroblasts; PT, primary tumour; RC, rectal carcinoma; TNM, tumour-node-metastasis; TSR, tumour-stroma ratio

* Corresponding author at: Department of Surgery, Leiden University Medical Center, Albinusdreef 2, 2333 ZA Leiden, the Netherlands.

E-mail address: w.e.mesker@lumc.nl (W.E. Mesker).

<https://doi.org/10.1016/j.ctarc.2025.100964>

Available online 14 July 2025

2468-2942/© 2025 The Author(s). Published by Elsevier Ltd. This is an open access article under the CC BY license (<http://creativecommons.org/licenses/by/4.0/>).

as described by the tumour-node-metastasis (TNM) classification [5–9]. However, the last decades, a paradigm shift has occurred in oncology research. The traditional focus on tumour epithelial cells is increasingly redirected to the tumour microenvironment as a crucial influencer of tumour behaviour [10,11]. Mainly composed of immune cells, including tumour-infiltrating T-cells and tumour-associated macrophages, vasculature and the angiogenesis process, the extracellular matrix including collagen, and activated quiescent fibroblasts, the tumour stroma is subject to extensive study [11–16]. Crosstalk between this dynamic entity and tumour epithelial cells disrupts the homeostasis and promotes tumorigenesis, in which the quiescent fibroblasts are activated. These cancer-associated fibroblasts (CAFs) have been identified as important contributors [11,16–18].

CAFs comprise a significant proportion of cells within the tumour stroma and have a proliferative phenotype. Furthermore, they actively induce neoplastic cell growth and through e.g. epithelial-to-mesenchymal transition, recruit more CAFs [11,16–18]. Studies moreover revealed the pivotal role of CAFs in the development and progression of CRC [19–21]. High levels of accumulated CAFs as well as a high amount of intratumoural stroma are known to predict the course of CRC [22–25]. Indeed, the tumour-stroma ratio (TSR), capturing this phenomenon, has iteratively proven to of predictive value to patient-related outcomes, with stroma-high tumours leading to worse survival [23,26–28] and poor response to (neo)adjuvant therapy [29–31].

Hence, tumour stroma and especially CAFs constitute attractive targets for improved CRC diagnosis and prognosis. One approach currently being explored in nuclear medicine is the targeting of fibroblast activation protein (FAP), a universal CAF-marker, with the developed fibroblast activation protein-inhibitor (FAPI) [32,33]. Coupled with a radioisotope label like [18F]Fluor or [68Ga]Gallium, FAPI is increasingly researched using PET/CT scanning to optimise tumour detection, tumour characterisation and even treatment strategies in CRC [34–36]. However, translational studies on the correlating histopathology level, determining FAP expression of CAFs in CRC, are scarce [37–40].

The aim of this study was therefore primarily to assess the levels and patterns of expression of FAP in CRC specimens, establishing a biological background for clinical implementation, which could potentially serve for future reference in pathology assessment. Secondly, we determine the association of the prognostic TSR parameter and the amount of FAP expression of CAFs in CRC. We hypothesized that FAP levels would correlate to TSR, as stroma-high tumours contain more CAFs, theoretically leading to a higher FAP expression. TSR combined with FAP expression could potentially then aid upfront selection of CRC patients for therapeutic strategies, e.g. identifying more aggressive and therapy-resistant stroma-high patients on imaging.

Materials and methods

Patients and material

For this retrospective study, we included 125 CRC patients operated between 2000–2016 at the Leiden University Medical Centre (LUMC): 50 stage III colon carcinoma (CC) and 75 stage II/III rectal carcinoma (RC). Paraffin blocks were collected of resection material from the most invasive part of the primary tumour (PT) of all CRC, of all resected lymph nodes (LNs) of stage III CRC, and of biopsy material from RC patients, as well as all associated clinicopathological data. Exclusion followed when blocks were missing, staining artefacts occurred, or if there was not enough tumour material present. All already available archival material and data were coded and handled according to the National Ethical Guidelines (“Code of proper secondary use of human tissue”). No informed consent was necessary under the legislation for this retrospective analysis. In short, a varied patient population was created to grant insight in potential FAP expression correlation to

different histopathology patterns: Supplementary Figure 1 shows a flowchart of ultimately included CRC patients ($N = 93$). Baseline characteristics, treatment types and patient-related outcomes of the cohorts are shown in Supplementary Table 1. General pathology characteristics of the cohorts are further summarized in Table 1.

Staining protocols

Additional 5 μm thick paraffin sections were cut from all collected archival blocks, on which standard haematoxylin and eosin (H&E) staining and immunohistochemical staining (IHC) using a FAP antibody (rabbit monoclonal antibody IgG, ERP20021, ab207178, Abcam - dilution 1:200) was performed, according to Sandberg et al. [20]. After deparaffinization and rehydration, antigen retrieval was performed using the PreTreatment Link Module (Dako), following mounting with antifade reagent, and lastly, counterstaining (DAPI, 2 $\mu\text{g}/\text{ml}$ Sigma-Aldrich).

Tumour stroma and pathology analysis

The H&E-stained slides were used for the TSR, scored by two trained independent researchers blinded for clinical data (MP and GWvP). Subsequently, categorisation into stroma-low ($\leq 50\%$ stroma) or stroma-high ($> 50\%$ stroma) followed according to van Pelt et al. [41]. (Supplementary Figure 2). Cohen’s interobserver agreement kappa’s were 0.87 for CC (almost perfect agreement; scored on PT), and 0.67 for RC (substantial agreement; scored on biopsy). As neoadjuvant treatment alters the tumour stromal compartment, e.g. creating fibrosis, the TSR in PT material in neoadjuvant treated RC is not representative [42]. However, as was proven in literature, the TSR of biopsy material is deemed representative for the TSR of the associated PTs [31,43], hence, this was used to categorize RC. In CC, as these patients did not receive neoadjuvant treatment, the complete PT material was available, and no biopsy material was collected. Moreover, we had previously observed that the LN containing the highest stromal percentage was significantly associated to patient outcomes, thus this LN was deemed representative for all LNs, as well [30,44].

FAP expression analysis

FAP expression was assessed by two observers, also blinded for clinical data (pathologist JHJMvK, researcher MP). Biopsies, PTs and associated LNs were all semi quantitatively scored on IHC slides, in stroma as well as tumour epithelium: (0) little to no, (1) heterogeneous, and (2) moderate to high expression. In LNs, distinction was made for assessments of the staining of metastases as well as healthy lymphoid tissue. For comparison and association to TSR for future implications, only moderate-high expression of FAP was deemed sufficient for potential outcomes.

Slide and statistical analysis

Slides were scanned with the Panoramic 250 scanner (3DHistech, Hungary) (tissue level pixel size $\sim 0.33\ \mu\text{m}/\text{pixel}$; 20x magnification). Annotations and figures were made using the 3DHistech SlideViewer 2.7 software. Continuous variables were expressed in medians with interquartile ranges (IQR), and nominal and ordinal variables in number of frequencies with corresponding percentages. Statistical analysis was performed using Chi-square analyses with significance determined at two-tailed P -values < 0.05 , using IBM SPSS Statistics 29.0.

Results

TSR findings

TSR characteristics per cohort are summarized in Table 2. A majority

Table 1
Overview of the general pathology variables of the CC and RC cohorts.

Characteristic (unit)	CC cohort (N = 40)	RC cohort (N = 53)
Tumour diameter – millimetres		
Median maximum diameter (range)	50 (15–125)	30 (0–120)
Residual tumour*		
R0 resection	40 (100)	51 (96)
R1 resection	0 (0)	1 (2)
R2 resection	0 (0)	1 (2)
y(p)T-category**		
y(p)T-category 0	0 (0)	3 (6)
y(p)T-category I	0 (0)	2 (4)
y(p)T-category II	2 (5)	19 (36)
y(p)T-category III	32 (80)	27 (51)
y(p)T-category IV	6 (15)	2 (4)
LN (median; range)		
LN examined	12 (4–50)	13 (3–27)
LN positive	2 (1–13)	0 (0–6)
LN – hurdle scoring		
N/A (no LN positive)	0 (0)	32 (61)
Positive LN	40 (100)	21 (40)
No hurdles, normal metastasis and scoring possible	15 (38)	12 (57)
Mucin abundantly present	7 (18)	2 (10)
Necrosis abundantly present	18 (45)	4 (19)
Fibrosis present	N/A	3 (14)
y(p)N-category**		
y(p)N-category 0	0 (0)	30 (57)
y(p)N-category I	27 (68)	20 (38)
y(p)N-category II	13 (33)	3 (6)
(y)pTNM-stage**		
(y)pTNM-stage 0	0 (0)	3 (6)
(y)pTNM-stage I	0 (0)	16 (30)
(y)pTNM-stage II	0 (0)	11 (21)
(y)pTNM-stage III	40 (100)	23 (43)
Tumour morphology (PT or biopsy)		
Adenocarcinoma	31 (78)	51 (96)
Mucinous adenocarcinoma	9 (23)	2 (4)
Differentiation grade tumour		
Well to moderate	4 (10)	9 (17)
Moderate to poorly	22 (55)	31 (59)
Poor to undifferentiated	7 (18)	2 (4)
N/A (no tumour)	0 (0)	4 (8)
Not determined	7 (18)	7 (13)
Pathology risk factors		
No risk factors present	3 (8)	15 (28)
Lymphatic invasion	1 (3)	1 (2)
Vascular invasion	3 (8)	2 (4)
Lymphangial invasion	2 (5)	1 (2)
Perineural invasion	1 (3)	5 (9)
Lymphatic and perineural invasion	0 (0)	1 (2)
All of the above	1 (3)	0 (0)
Not determined	29 (73)	29 (53)
Tumour response***		
N/A (no neoadjuvant therapy)	40 (100)	12 (23)
No or nearly no pathological response	N/A	28 (53)
Partial pathological response (pPR)	N/A	19 (18)
Complete pathological response (pCR)	N/A	3 (6)
Tumour regression grade (TRG)****		
N/A (no neoadjuvant therapy)	40 (100)	12 (23)
Absence of regressive changes (TRG5)	N/A	12 (23)
Residual tumour cells outgrowing fibrosis (TRG4)	N/A	16 (30)
More residual tumour cells but fibrosis predominates (TRG3)	N/A	5 (9)
Rare viable tumour cells (TRG2)	N/A	5 (9)
Complete regression, no viable tumour cells (TRG1)	N/A	3 (6)
Microsatellite status		
Not determined	31 (78)	36 (68)

Table 1 (continued)

Characteristic (unit)	CC cohort (N = 40)	RC cohort (N = 53)
Determined, and		
Microsatellite instable (MSI) and/or deficient mismatch repair (dMMR) enzymes	0 (0)	0 (0)
Microsatellite stable (MSS) and/or proficient mismatch repair (pMMR) enzymes	9 (22)	17 (32)
Mutational burden		
No mutational analysis performed	32 (80)	45 (85)
Performed, and		
No mutations found	4 (10)	2 (4)
KRAS mutation	4 (10)	5 (9)
BRAF mutation	0 (0)	0 (0)
APC mutation	0 (0)	1 (2)

All variables are given as absolute numbers with associated percentages or medians with ranges (minimum-maximum).

Sum of percentages can be less or >100 due to rounding.

CC, colon carcinoma; LN, lymph node; PT, primary tumour; RC, rectal carcinoma; TNM, tumour-node metastasis.

* Residual tumour according to Wittekind (2009).

** Different versions of the TNM classification were used, here all variables are converted to the AJCC/UICC TNM version 5 (1997).

*** Tumour response is roughly categorized in three; no/partial/complete response.

**** Tumour regression grade as categorized by Mandard.

of both CC (scored on PT; $N = 22$, 55 %) and RC (scored on biopsy; $N = 30$, 57 %) were stroma-low, similar to previous studies [23,26–28]. The TSR of biopsies in all RC and their associated PT did not completely correlate ($P = 0.053$; Supplementary Table 2), caused by a large insignificant effect on neoadjuvant treated RC PTs ($P = 0.785$; Supplementary Table 2), illustrating that the TSR can not be scored in resected material due to extensive fibrosis induced by any neoadjuvant treatment [45]. The TSR of treatment-naïve RC biopsies did however significantly correlate to the TSR of the PT ($P = 0.007$), which confirms the reliability and representativeness of biopsy-assessed TSR scores (Supplementary Table 2).

In total, we analysed 288 CRC LNs, of which 125 (43 %) were positive for metastasis, accounting for 61 patients (66 %; 40 CC and 21 RC patients). The TSR of LNs with metastases was not associated with the TSR score in the PT ($P = 0.529$ in CRC; Table 3), emphasising their heterogeneity. A trend was seen in stroma-high CC patients that their LNs were more often difficult to score due to e.g. necrosis ($P = 0.071$), whereas in RC merely 2 patients had stroma-high tumour-positive LNs, both potentially skewing results (Supplementary Table 3).

FAP expression

General FAP characteristics are given in Table 1. During microscopic analysis of FAP expression, various patterns were noted and scored accordingly, illustrated by Fig. 1. FAP was expressed in the majority of CRC patients (78 in CRC, 33 in CC, 83 %; and 47 in RC, 89 %) (Fig. 1A–B), as well as in associated LN metastases (87 % of all CRC tumour-positive LN) (Fig. 1C–D). However, levels of FAP expression varied and could also be heterogeneous throughout the tumour (61 % in CRC PT) (Fig. 1E–F). In some cases, also some FAP expression was seen in tumour epithelium of PT as well (51 % in CRC, mostly in RC after neoadjuvant treatment [75 %]) (Fig. 1G–H). FAP was expressed mostly in areas of active remodelling, i.e. the invasive front (78 in CRC; 84 %). Overall, there was often a discrepancy in intensity of FAP expressed by biopsy and PT, as well as between PT and LN (Table 1).

Correlations FAP expression and TSR and other findings

In ascertaining the correlation between TSR and FAP expression in

Table 2

Overview of the TSR and FAP variables of the CRC and separate CC and RC cohorts.

Characteristic (unit)	CRC cohort (N = 93)	CC cohort (N = 40)	RC cohort (N = 53)
TSR – biopsy			
Stroma-low	30 (32)	N/A	30 (57)
Stroma-high	23 (25)	N/A	23 (43)
N/A (no biopsy assessed)	40 (43)	40 (100)	N/A
TSR – PT*			
Stroma-low	38 (41)	22 (55)	16 (30)
Stroma-high	52 (56)	18 (45)	34 (64)
N/A (no tumour)	3 (3)	N/A	3 (6)
TSR – representative LN**			
Stroma-low	51 (55)	22 (55)	29 (55)
Stroma-high	20 (22)	18 (45)	2 (4)
N/A (no LN positive)	22 (24)	0 (0)	22 (42)
FAP overall expression – biopsy			
Little to no expression	6 (6)	N/A	6 (11)
Heterogeneous expression	26 (28)	N/A	26 (49)
Moderate to high expression	21 (23)	N/A	21 (40)
N/A (no biopsy assessed)	40 (43)	40 (100)	N/A
FAP expression tumour epithelium – biopsy			
No, only tumour stroma	23 (25)	N/A	23 (43)
Heterogeneous expression	18 (19)	N/A	18 (34)
Yes, high expression in tumour epithelium	12 (13)	N/A	12 (23)
N/A (no biopsy assessed)	40 (43)	40 (100)	N/A
FAP overall expression – PT			
Little to no expression	11 (12)	7 (18)	4 (8)
Any expression, of which	82 (88)	33 (83)	49 (92)
Heterogeneous expression	47 (61)	25 (63)	32 (60)
Moderate to high expression	25 (27)	8 (20)	17 (32)
FAP expression tumour epithelium – PT			
No, only tumour stroma	43 (46)	33 (83)	10 (19)
Yes, any FAP expression, of which	47 (51)	7 (18)	40 (75)
Heterogeneous expression	26 (28)	5 (13)	21 (40)
High expression in tumour epithelium	21 (23)	2 (5)	19 (36)
N/A (no tumour)	3 (3)	N/A	3 (6)
FAP overall expression – representative LN**			
N/A (no LN positive)	32 (34)	0 (0)	32 (60)
Positive LN, of which	61 (66)	40 (100)	21 (40)
Little to no expression	15 (25)	14 (35)	1 (2)
Heterogeneous expression	21 (32)	17 (43)	4 (8)
Moderate to high expression	25 (41)	9 (23)	16 (30)
FAP expression tumour epithelium – representative LN**			
N/A (no LN positive)	32 (34)	0 (0)	32 (60)
Expression, of which	61 (66)	40 (100)	21 (40)
No, only expression in tumour stroma	35 (57)	32 (80)	3 (14)
Heterogeneous expression	15 (25)	8 (20)	7 (33)
Yes, moderate to high expression in tumour epithelium	11 (18)	0 (0)	11 (52)
FAP expression – general			
Equal distribution of FAP expression	15 (16)	7 (18)	8 (15)
High expression in remodelling areas	78 (84)	33 (83)	45 (85)
FAP discrepancy in expression – biopsy and PT			
No discrepancy, similar expression	25 (27)	N/A	25 (47)
Slight discrepancy, biopsy higher	14 (15)	N/A	14 (26)
Slight discrepancy, PT higher	12 (13)	N/A	12 (23)
Major discrepancy	2 (2)	N/A	2 (4)
N/A (no biopsy)	40 (43)	40 (100)	N/A

Table 2 (continued)

Characteristic (unit)	CRC cohort (N = 93)	CC cohort (N = 40)	RC cohort (N = 53)
FAP discrepancy in expression – PT and representative LN**			
No discrepancy, similar expression	27 (29)	16 (40)	11 (21)
Slight discrepancy, PT higher	9 (10)	9 (23)	0 (0)
Slight discrepancy, LN higher	19 (20)	11 (28)	8 (15)
Major discrepancy	6 (6)	4 (10)	2 (4)
N/A (no LN positive)	32 (34)	0 (0)	32 (60)

All variables are given as absolute numbers with associated percentages or medians with IQR.

Sum of percentages can be less or >100 due to rounding.

CC, colon carcinoma; FAP, fibroblast activation protein; IQR, interquartile range; LN, lymph node.

N/A, not applicable; PT, primary tumour; RC, rectal carcinoma; TSR, tumour-stroma ratio.

* All primary tumours are shown here, including those with neoadjuvant treatment.

** Representable lymph node is the lymph node with most tumour stroma.

CRC, although stroma-high CRC more often expressed higher levels of FAP, this did not reach significance ($P = 0.428$ in CRC; $P = 0.470$ in CC and $P = 0.615$ in RC, respectively) in their counterpart nor in their LNs (Table 3). Despite the fact that the majority of PTs and LN metastases express FAP, still 22 % of all analysed CRC tumour-positive LN did not stain for FAP (Supplementary Table 3). Moreover, in 22 % of tumour-negative CRC LNs, FAP conversely did get expressed, e.g. in overactive germinal centres (Fig. 2A-B). A mean percentage of 69 % of all analysed CRC LNs per patient was found that was tumour-positive and had corresponding FAP-positivity, whereas 31 % of tumour-positive LNs did not express FAP, and 14 % of tumour-negative LNs were actually FAP-positive within the patient (Supplementary Table 3).

Interestingly, the sporadically present tumour deposits often strongly expressed FAP, potentially illustrating tumour aggressiveness (Fig. 2C-D). In this study, no correlation could be found between TSR scores of biopsies and predicted tumour regression grade or response of pathological TNM stage (ypTNM) in RC, although a large bias exists in treatment type ($P = 0.022$) and a trend towards higher a priori stages in stroma-high RC ($P = 0.332$) (Table 2). We also observed, of important note, in mucosa, for instance post-radiation, expression of FAP as well, i. e. in one RC patient with a pathological complete response (Fig. 2E-F).

Discussion

In this study, we hypothesized that stroma-high CRC, composed of more CAFs, would have higher FAP-marker expression. Theoretically, this could aid upfront selection of patients for treatment strategies, where for instance on a future FAPI PET/CT scan, more tracer uptake would indicate more aggressive and therapy-resistant stroma-high tumours. However, no direct correlation between the well-established TSR parameter and FAP expression was observed. Moreover, although FAP was expressed in the majority of CRC patient material, this was not ubiquitous and more importantly, also non-tumourous tissue stained positive for FAP. In conclusion, our results elucidate a biological background in contrast to current literature, necessitating care on the direct translation of FAPI as radiopharmaceutical for CRC detection and staging, which is increasingly researched, emphasizing the importance of a multidisciplinary approach.

FAP is a proteolytic enzyme on the cell surface of CAFs, promoting tumour invasion through processes like active extracellular matrix degradation and tissue remodelling [46]. Most tumour types contain CAFs expressing FAP, including gastrointestinal cancers as also described by Mona et al. [37]. Our results confirm that the majority of CRC indeed expressed FAP, however, that this was more intense towards the invasive front. This most likely explains the discrepancy with TSR scores, which are generally acquired from the tumour centre [20,41,47].

Table 3
Comparison of stroma-low and stroma-high tumours within the CC and RC cohorts.

Characteristic (unit)	CRC cohort (N = 93)			CC cohort (N = 40)			RC cohort (N = 53)		
	Stroma-low (N = 52)	Stroma-high (N = 41)	P-value	Stroma-low (PT; N = 22)	Stroma-high (PT; N = 18)	P-value	Stroma-low (biopsy; N = 30)	Stroma-high (biopsy; N = 23)	P-value
Clinical TNM-stage*			0.705 [#]			0.720 [#]			0.332 [#]
cTNM-stage I	1 (2)	0 (0)		0 (0)	0 (0)		1 (3)	0 (0)	
cTNM-stage II	17 (33)	12 (29)		6 (27)	7 (39)		11 (37)	5 (22)	
cTNM-stage II/III**	12 (23)	8 (20)		11 (50)	8 (44)		1 (3)	0 (0)	
cTNM-stage III	22 (42)	21 (51)		5 (23)	3 (17)		17 (57)	18 (78)	
Treatment type, grouped			0.141 [#]			0.676 [#]			0.022 [#]
Neoadjuvant therapy and surgery	20 (39)	21 (51)		0 (0)	0 (0)		20 (67)	21 (91)	
Surgery and adjuvant therapy	12 (23)	12 (29)		12 (55)	11 (61)		0 (0)	1 (4)	
Surgery alone	20 (39)	8 (20)		10 (45)	7 (39)		10 (33)	1 (4)	
Pathology risk factors***									
Not determined	31 (60)	26 (63)		18 (82)	11 (61)		13 (43)	15 (65)	
Determined, and	21 (40)	15 (37)	0.735 [#]	4 (18)	7 (39)	0.125 [#]	17 (57)	8 (35)	0.861 [#]
No pathology risk factors present	10 (48)	8 (53)		0 (0)	3 (43)		10 (59)	5 (63)	
Yes, 1 or more risk factors present	11 (52)	7 (47)		4 (100)	4 (57)		7 (41)	3 (38)	
FAP expression – with counterpart			0.428 [#]			0.470 [#]			0.615 [#]
Little expression (no - heterogeneous expression)	37 (71)	26 (63)		18 (82)	13 (72)		19 (63)	13 (57)	
Moderate to high expression	15 (29)	15 (37)		4 (18)	5 (28)		11 (37)	10 (44)	
FAP in representative LN****									
N/A (missing, no LN positive)	18 (35)	14 (34)		0 (0)	0 (0)		18 (60)	14 (61)	
Positive LN, of which	34 (65)	27 (66)	0.191 [#]	22 (100)	18 (100)	0.714 [#]	12 (40)	9 (39)	0.055 [#]
Little expression (no - heterogeneous expression)	17 (50)	18 (67)		16 (73)	14 (78)		1 (8)	4 (44)	
Moderate to high expression	17 (50)	9 (33)		6 (27)	4 (22)		11 (92)	5 (56)	
Any FAP expression in tumour epithelium – with counterpart			0.576 [#]			0.477 [#]			0.259 [#]
No, only in tumour stroma	30 (58)	26 (63)		19 (86)	14 (78)		11 (37)	12 (52)	
Yes, also some in tumour epithelium	22 (42)	15 (37)		3 (14)	4 (22)		19 (63)	11 (48)	
FAP expression in remodelling areas			0.431 [#]			0.477 [#]			0.683 [#]
Equal distribution of FAP expression	7 (14)	8 (20)		3 (14)	4 (22)		4 (13)	4 (17)	
High expression in remodelling areas	45 (87)	33 (81)		19 (86)	14 (78)		26 (87)	19 (83)	
FAP discrepancy – biopsy-PT			N/A			N/A			0.657 [#]
No discrepancy, similar expression	N/A	N/A		N/A	N/A		15 (52)	10 (46)	
Yes, any discrepancy	N/A	N/A		N/A	N/A		14 (48)	12 (55)	
FAP discrepancy – PT-representative LN****									
N/A (missing, no LN positive)	18 (35)	14 (34)		0 (0)	0 (0)		18 (60)	14 (61)	
Positive LN, of which	34 (65)	27 (66)	0.586 [#]	22 (100)	18 (100)	0.604 [#]	12 (40)	9 (39)	0.801 [#]
No discrepancy, similar expression	14 (41)	13 (48)		8 (36)	8 (44)		6 (50)	5 (56)	
Yes, any discrepancy	20 (59)	14 (52)		14 (64)	10 (56)		6 (50)	4 (44)	
Tumour response*****			N/A			N/A			0.864 [#]
No or nearly no pathological response	N/A	N/A		N/A	N/A		9 (45)	10 (46)	
Partial pathological response (pPR)	N/A	N/A		N/A	N/A		10 (50)	10 (46)	
Complete pathological response (pCR)	N/A	N/A		N/A	N/A		1 (5)	2 (9)	
Pathological TNM-stage*			0.828 [#]			N/A			0.829 [#]
(y)pTNM-stage 0	1 (2)	2 (5)		0 (0)	0 (0)		1 (3)	2 (9)	
(y)pTNM-stage I	9 (17)	7 (17)		0 (0)	0 (0)		9 (30)	7 (30)	
(y)pTNM-stage II	7 (14)	4 (10)		0 (0)	0 (0)		7 (23)	4 (17)	
(y)pTNM-stage III	35 (67)	28 (68)		22 (100)	18 (100)		13 (43)	10 (44)	

All variables are given as absolute numbers with associated percentages. Sum of percentages can be less or >100 due to rounding.

CC, colon carcinoma; FAP, fibroblast activation protein; LN, lymph node; N/A, not applicable; PT, primary tumour; RC, rectal carcinoma; TNM, tumour-node-metastasis; TSR, tumour-stroma ratio.

* Different versions of the TNM classification were used, here all variables are converted to the AJCC/UICC TNM version 5 (1997).

** Stage II/III is given in case no imaging is performed and locoregional extent of disease is uncertain.

*** Pathology risk factors include lymphatic invasion, venous invasion, perineural invasion.

**** Representable lymph node is the lymph node with most tumour stroma.

***** Tumour response is roughly categorized in three; no/partial/complete response.
Calculated with the Chi-square test.

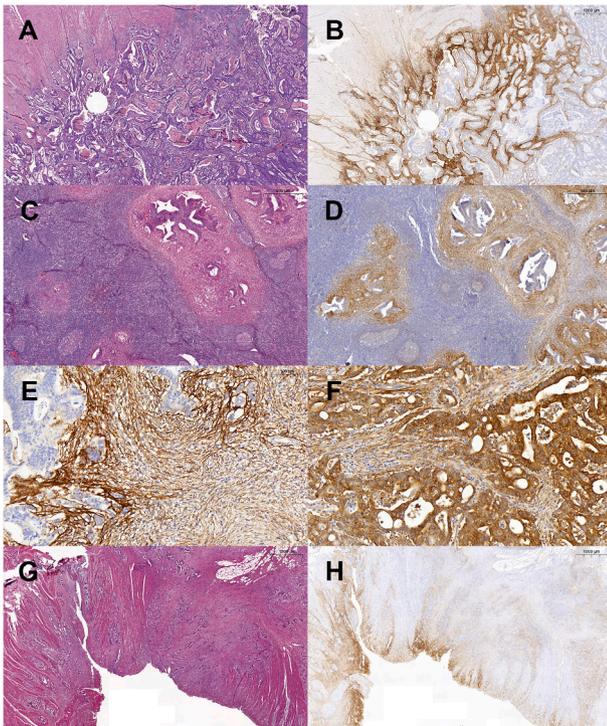

Fig. 1. A-B) Haematoxylin-and-eosin (H&E)-stained slide and immunohistochemistry-stained fibroblast activation protein (FAP) slide examples of a primary tumour and expression towards the invasive front. Punch hole for localisation (2.0x magnification). C-D) H&E and FAP examples of lymph node metastases (5.0x magnification). E-F) FAP expression in stroma with stained CAFs, compared to strong staining of FAP in tumour epithelial cells more than in stroma (20.0x magnification). G-H) H&E and FAP examples of a primary tumour with heterogeneous expression (2.0x magnification).

Interestingly, we observed strong staining for FAP in the sporadically present tumour deposits and extramural venous invasion. This is corroborated with other literature, stating that higher FAP expression or FAP expression in tumour epithelium was associated with more invasive tumours [46,48], emphasizing the correlation of FAP expression and tumour aggressiveness.

Traditionally, after an initial diagnosis with an endoscopic biopsy, determining extent of disease as major characteristic of tumour behaviour, is important for diagnosis and prognosis prediction, also in CRC [6, 7]. This assessment of PT, LNs and potential distant metastases, using the TNM stage classification, is concurrently performed through imaging [5]. However, especially accurate nodal staging remains challenging despite current high-standard imaging modalities and techniques [49–51]. Since FAPI PET/CT scanning could improve staging as described in literature [52,53], and as we had previously seen that most LN metastases, independent from size, contain tumour stroma [54], we aimed to determine in this present study whether FAP, as a proven derivative of FAPI PET/CT imaging, might indeed theoretically, biologically, improve diagnostic accuracy [37].

However, our results illustrate that FAP expression was prone to variation. Not all CRC expressed FAP, and moreover, non-cancerous tissue could also exhibit FAP expression. Although this could in part be due to general intratumoural heterogeneity [55], the clinical consequences are far-reaching. In a few cases, when directly translating FAP expression to future FAPI tracer uptake in LNs for instance, this could have potentially lead to understaging in a patient. As an observed FAP-negative but tumour-positive LN could in turn lead to a clinical

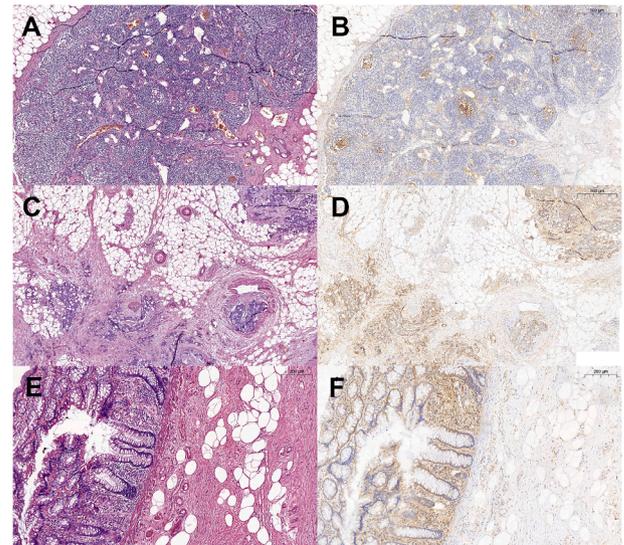

Fig. 2. A-B) Haematoxylin-and-eosin (H&E)-stained slide and immunohistochemistry-stained fibroblast activation protein (FAP) slide of a tumour-negative lymph node metastasis but positive FAP expression (10.0x magnification). C-D) H&E and FAP examples of a tumour deposit and extramural venous invasion, strongly staining for FAP, illustrating aggressiveness (5.0x magnification). E-F) H&E orientation for FAP expression in post-radiation mucosa in a CRC patient with a pathological complete response (10.0x magnification).

stage II but pathological stage III tumour, this could have necessitated other (neo)treatment strategies [6,7]. Examples from literature also mention specifically FAP staining in post-radiation mucosa, dysplasia or fibrosis [39,56], which our results corroborated, e.g. FAP expression in some patients with pathological complete response. Consequently, RC watch-and-wait strategies [57] could be rendered insufficient with mere FAPI PET/CT in follow-up, as these patients could be subjected to surgeries while potentially have reached a complete regression of their tumour. Especially with the rise of newer neoadjuvant chemoradiotherapy combination regimens, like the total neoadjuvant treatment strategy or RAPIDO trail [58], this could influence diagnostic results. Also, non-oncologic diseases leading to fibrosis, scarring or inflammation like Crohn's disease have been found to influence FAPI-uptake [59,60], rendering assessment in patients with chronic illnesses inaccurate and requiring further research [61].

Importantly, while FAP is widely researched and deemed the universal CAF-marker, there are however, many CAF subtypes. Derived from a variety of origins through direct recruitment or an epithelial-to-mesenchymal transition, a concrete molecular consensus is thus lacking for this heterogeneous group and merely distinguishable from tumour epithelial cells by using panels with different markers [20,62]. CAFs are generally associated with tumour invasion and other hallmarks of tumour aggressiveness, such as treatment resistance, angiogenesis and immunosuppression, e.g. by producing growth factors and inflammatory cytokines (inflammatory CAFs; iCAF). Contrarily, some exhibit anti-tumoural properties, for instance in antigen-presenting (apCAF) subtypes, or even dual functions, like alpha-smooth muscle actin-expressing CAFs, identifying a more myofibroblast-like (myCAF) cell [63,64]. Solely focussing on FAP could thus possibly lead to underrepresentation of fibroblast presence or even misinterpretation of tumour behaviour. Furthermore, CAF subtypes in metastases have been shown to vary from those remaining in the PT, more actively inducing cell invasion and are of deleterious influence on patient survival [65,66]. Crucial research is

therefore currently being initiated to unravel this complex entity [67].

This study has some limitations. We performed a single-centre study with a relatively small patient cohort, also hindering patient-related outcome analyses, with inclusions up until 2016. Novel treatment strategies are hence not taken into account, and moreover, data on currently per protocol analysed microsatellite or mutational status [6,7], was scarce or not available. Additionally, a limitation also pertained to our semi quantitative scoring methodology. Although these semi quantitative measures are often used [68], e.g. in Mona et al. [29], visual assessment could potentially lead to suboptimal scores [69]. Standardisation or automatic analysis using artificial intelligence could overcome this hurdle in the future and support the increasing workload for pathologists, as is already being endeavoured with the TSR [70]. Lastly, despite the possibility of some variations of the chemical compounds within the FAPI-tracer, which could in theory lead to a minor discrepancy with standard IHC staining with the FAP antibody [34], the biodistribution did previously correlate, granting a representative insight in CRC [37,38]. Results of future studies on the correlation between FAPI uptake on imaging and pathology assessment are awaited, like the upcoming clinical trials FAPI-CRC1 (NCT05209750) and FoCUS (NCT06191120).

However, this study has strengths as well, including the in-depth analysis of a wide variety of CRC patients, hence establishing a literal biological framework for current trends in research. Although our study did not find a direct correlation between biopsy-scored TSR and the response on treatment and/or tumour regression grade in RC, most likely due to bias, we aim to analyse this specifically in a larger future study. Moreover, as our research group had previously found that the TSR in LN metastases formed an additional prognostic parameter, we assessed whether FAP expression in LNs could be predicted by the PT [44]. The TSR scores, however, like FAP expression, show high heterogeneity between the PT and LNs, highlighting once again the importance of analysing all LNs in pathology, as stroma-high LN metastases indicate more aggressive tumours and lead to worse patient-related outcomes [30,44].

In conclusion, CRC and associated positive LNs can express FAP, though this is subject to variation, necessitating care in translating future intensity of FAPI-PET/CT directly into clinical results, e.g. tumour characterisation. No clear agreement between TSR and FAP expression exists, hindering prediction of a TSR score in patients from mere imaging of uptake through FAPI PET/CT scanning and underlining the importance of collaboration for pathology assessment. In light of the increasing interest and research the past years, these findings need to be considered when FAPI as radiopharmaceutical in PET/CT scanning is implemented to improve CRC staging, emphasizing the need for a multidisciplinary approach.

CRedit authorship contribution statement

Meaghan Polack: Formal analysis, Writing – original draft, Methodology, Visualization, Investigation, Conceptualization. **Gabi W. van Pelt:** Investigation, Formal analysis. **Augustinus S.L.P. Crobach:** Writing – review & editing, Methodology. **Lioe-Fee de Geus-Oei:** Writing – review & editing. **Rob A.E.M. Tollenaar:** Writing – review & editing. **J.Han J.M. van Krieken:** Methodology, Investigation, Writing – review & editing, Supervision. **Wilma E. Mesker:** Writing – review & editing, Funding acquisition, Methodology, Conceptualization, Supervision.

Declaration of competing interest

The authors declare the following financial interests/personal relationships which may be considered as potential competing interests:

Dr. Wilma E. Mesker reports financial support was provided by Bollenstreekfonds, Hillegom, the Netherlands. If there are other authors, they declare that they have no known competing financial interests or

personal relationships that could have appeared to influence the work reported in this paper.

Acknowledgements

We thank Cindy Cano Ramos, Shriya Boedhai and Lois Stokkers for their work in the lab, along with Ronald van Vlierberghe and Geeske Dekker-Ensink for laboratory support and scanning.

Funding

This work was supported by the Bollenstreekfonds, Hillegom, the Netherlands [no grant number]. This funder had no role in study design, data collection and analysis, nor in the decision to publish, nor in the preparation of the manuscript.

Data availability

The datasets generated during and/or analysed during this study is available in anonymized form upon reasonable request from the corresponding author.

Supplementary materials

Supplementary material associated with this article can be found, in the online version, at [doi:10.1016/j.ctarc.2025.100964](https://doi.org/10.1016/j.ctarc.2025.100964).

References

- [1] E. Dekker, et al., Colorectal Cancer. *Lancet* 394 (10207) (2019) 1467–1480.
- [2] F. Bray, et al., Global cancer statistics 2022: GLOBOCAN estimates of incidence and mortality worldwide for 36 cancers in 185 countries, *CA Cancer J. Clin.* 74 (3) (2024) 229–263.
- [3] S. Ahmadpour, et al., Early detection of colorectal cancer: conventional techniques and current biomarkers, *Curr. Cancer Ther. Rev.* 20 (4) (2024) 327–340.
- [4] M.P. Modarres, et al., Alterations of the gut microbiome and metabolome following: a opportunity for early detection of colorectal cancer, *Curr. Cancer Ther. Rev.* 21 (1) (2025) 10–22.
- [5] J.D. Brierley, M.K. Gospodarowicz, C. Wittekind, *The TNM classification of malignant tumours*, 8 ed, Wiley Blackwell, 2016.
- [6] G. Argiles, et al., Localised colon cancer: ESMO Clinical Practice Guidelines for diagnosis, treatment and follow-up, *Ann. Oncol.* 31 (10) (2020) 1291–1305.
- [7] R. Glynne-Jones, et al., Rectal cancer: ESMO Clinical Practice Guidelines for diagnosis, treatment and follow-up, *Ann. Oncol.* 29 (Suppl 4) (2018) iv263.
- [8] A. Cervantes, et al., Metastatic colorectal cancer: ESMO Clinical Practice Guideline for diagnosis, treatment and follow-up, *Ann. Oncol.* 34 (1) (2023) 10–32.
- [9] M.R. Weiser, *AJCC 8th edition: colorectal cancer*, *Ann. Surg. Oncol.* 25 (6) (2018) 1454–1455.
- [10] F.R. Balkwill, M. Capasso, T. Hagemann, The tumor microenvironment at a glance, *J. Cell Sci.* 125 (Pt 23) (2012) 5591–5596.
- [11] R.M. Bremnes, et al., The role of tumor stroma in cancer progression and prognosis: emphasis on carcinoma-associated fibroblasts and non-small cell lung cancer, *J. Thorac. Oncol.* 6 (1) (2011) 209–217.
- [12] F. Pagès, et al., International validation of the consensus Immunoscore for the classification of colon cancer: a prognostic and accuracy study, *Lancet* 391 (10135) (2018) 2128–2139.
- [13] S. Ahmadpour, et al., The effects of tumor-derived supernatants (TDS) on cancer cell progression: a review and update on carcinogenesis and immunotherapy, *Cancer Treat. Res. Commun.* 40 (2024) 100823.
- [14] P. Lorestani, et al., The complex role of macrophages in pancreatic cancer tumor microenvironment: a review on cancer progression and potential therapeutic targets, *Discov. Oncol.* 15 (1) (2024) 369.
- [15] C. Ravensbergen, et al., Whole-slide ECM imaging reveals dense fibrous matrix as a high-risk factor for recurrence in stage II colon cancer, *bioRxiv* (2024) 2024.11.14.622985.
- [16] E. D'Arcangelo, et al., The life cycle of cancer-associated fibroblasts within the tumour stroma and its importance in disease outcome, *Br. J. Cancer.* 122 (7) (2020) 931–942.
- [17] L.M. Henrich, et al., The impact of cancer-associated fibroblasts on the biology and progression of colorectal carcinomas, *Genes. (Basel)* (2) (2024) 15.
- [18] R. Kalluri, The biology and function of fibroblasts in cancer, *Nat. Rev. Cancer* 16 (9) (2016) 582–598.
- [19] V. Koliariaki, et al., Mesenchymal cells in colon cancer, *Gastroenterology* 152 (5) (2017) 964–979.
- [20] T.P. Sandberg, et al., Increased expression of cancer-associated fibroblast markers at the invasive front and its association with tumor-stroma ratio in colorectal cancer, *BMC. Cancer* 19 (1) (2019) 284.

- [21] T. Tsujino, et al., Stromal myofibroblasts predict disease recurrence for colorectal cancer, *Clin. Cancer Res.* 13 (7) (2007) 2082–2090.
- [22] M.L. Wikberg, et al., High intratumoral expression of fibroblast activation protein (FAP) in colon cancer is associated with poorer patient prognosis, *Tumour. Biol.* 34 (2) (2013) 1013–1020.
- [23] W.E. Mesker, et al., The carcinoma-stromal ratio of colon carcinoma is an independent factor for survival compared to lymph node status and tumor stage, *Cell Oncol.* 29 (5) (2007) 387–398.
- [24] N.I. Nissen, M. Karsdal, N. Willumsen, Collagens and Cancer associated fibroblasts in the reactive stroma and its relation to cancer biology, *J. Exp. Clin. Cancer Res.* 38 (1) (2019) 115.
- [25] M. Coto-Llerena, et al., High expression of FAP in colorectal cancer is associated with angiogenesis and immunoregulation processes, *Front. Oncol.* 10 (2020) 979.
- [26] A. Huijbers, et al., The proportion of tumor-stroma as a strong prognosticator for stage II and III colon cancer patients: validation in the VICTOR trial, *Ann. Oncol.* 24 (1) (2013) 179–185.
- [27] S.M. Zunder, et al., Predictive potential of tumour-stroma ratio on benefit from adjuvant bevacizumab in high-risk stage II and stage III colon cancer, *Br. J. Cancer* 119 (2) (2018) 164–169.
- [28] M. Polack, et al., Results from the UNITED study: a multicenter study validating the prognostic effect of the tumor–stroma ratio in colon cancer, *ESMO Open* 9 (4) (2024) 102988.
- [29] G.W. van Pelt, et al., The value of tumor-stroma ratio as predictor of pathologic response after neoadjuvant chemoradiotherapy in esophageal cancer, *Clin. Transl. Radiat. Oncol.* 20 (2020) 39–44.
- [30] M.T.A. Strous, et al., A high tumour-stroma ratio (TSR) in colon tumours and its metastatic lymph nodes predicts poor cancer-free survival and chemo resistance, *Clin. Transl. Oncol.* 24 (6) (2022) 1047–1058.
- [31] J.H. Park, et al., Preoperative, biopsy-based assessment of the tumour microenvironment in patients with primary operable colorectal cancer, *J. Pathol. Clin. Res.* 6 (1) (2020) 30–39.
- [32] K. Dendl, et al., The role of fibroblast activation protein ligands in oncologic PET imaging, *PET. Clin.* 16 (3) (2021) 341–351.
- [33] S. Koustoulidou, et al., Cancer-associated fibroblasts as players in Cancer development and progression and their role in targeted radionuclide imaging and therapy, *Cancers. (Basel)* (5) (2021) 13.
- [34] F.L. Giesel, et al., (68)Ga-FAPI PET/CT: biodistribution and preliminary dosimetry estimate of 2 DOTA-containing FAP-targeting agents in patients with various cancers, *J. Nucl. Med.* 60 (3) (2019) 386–392.
- [35] C. Kratochwil, et al., (68)Ga-FAPI PET/CT: tracer uptake in 28 different kinds of cancer, *J. Nucl. Med.* 60 (6) (2019) 801–805.
- [36] S.A. Koerber, et al., The role of (68)Ga-FAPI PET/CT for patients with malignancies of the lower gastrointestinal tract: first clinical experience, *J. Nucl. Med.* 61 (9) (2020) 1331–1336.
- [37] C.E. Mona, et al., Correlation of (68)Ga-FAPI-46 PET biodistribution with FAP expression by immunohistochemistry in patients with solid cancers: interim analysis of a prospective translational exploratory study, *J. Nucl. Med.* 63 (7) (2022) 1021–1026.
- [38] E. Strating, et al., Fibroblast activation protein identifies Consensus Molecular Subtype 4 in colorectal cancer and allows its detection by (68)Ga-FAPI-PET imaging, *Br. J. Cancer* 127 (1) (2022) 145–155.
- [39] H. Dadgar, et al., Exploring the efficacy of FAPI PET/CT in the diagnosis and treatment management of colorectal cancer: a comprehensive literature review and initial experience, *Clin. Transl. Imaging* (2024).
- [40] D. Zboralski, et al., Preclinical evaluation of FAP-2286 for fibroblast activation protein targeted radionuclide imaging and therapy, *Eur. J. Nucl. Med. Mol. Imaging* 49 (11) (2022) 3651–3667.
- [41] G.W. van Pelt, et al., Scoring the tumor-stroma ratio in colon cancer: procedure and recommendations, *Virchows Arch.* 473 (4) (2018) 405–412.
- [42] I. Nagtegaal, et al., Morphological changes in tumour type after radiotherapy are accompanied by changes in gene expression profile but not in clinical behaviour, *J. Pathol.* 204 (2) (2004) 183–192.
- [43] M.T.A. Strous, et al., Tumour-stroma ratio to predict pathological response to neoadjuvant treatment in rectal cancer, *Surg. Oncol.* 45 (2022) 101862.
- [44] G.W. van Pelt, et al., Stroma-high lymph node involvement predicts poor survival more accurately for patients with stage III colon cancer, *J. Med. Surg. Pathol.* (02) (2016) 1.
- [45] F. Prall, et al., Tumour regression and mesorectal lymph node changes after intensified neoadjuvant chemoradiation for carcinoma of the rectum, *APMIS* 114 (3) (2006) 201–210.
- [46] N. Basalova, et al., Fibroblast activation protein alpha (FAP α) in fibrosis: beyond a perspective marker for activated stromal cells? *Biomolecules* (12) (2023) 13.
- [47] G.W. van Pelt, et al., The tumour-stroma ratio in colon cancer: the biological role and its prognostic impact, *Histopathology* 73 (2) (2018) 197–206.
- [48] M. Janani, et al., Association of future cancer metastases with fibroblast activation protein- α : a systematic review and meta-analysis, *Front. Oncol.* 14 (2024) 1339050.
- [49] V. Tudyka, et al., EURECCA consensus conference highlights about colon & rectal cancer multidisciplinary management: the radiology experts review, *Eur. J. Surg. Oncol.* 40 (4) (2014) 469–475.
- [50] N.P.M. Brouwer, et al., Clinical lymph node staging in colorectal cancer; a flip of the coin? *Eur. J. Surg. Oncol.* 44 (8) (2018) 1241–1246.
- [51] R.G.H. Beets-Tan, et al., Magnetic resonance imaging for clinical management of rectal cancer: updated recommendations from the 2016 European Society of Gastrointestinal and Abdominal Radiology (ESGAR) consensus meeting, *Eur. Radiol.* 28 (4) (2018) 1465–1475.
- [52] H. Kömek, et al., Comparison of [68Ga]Ga-DOTA-FAPI-04 PET/CT and [18F]FDG PET/CT in colorectal cancer, *Eur. J. Nucl. Med. Mol. Imaging* 49 (11) (2022) 3898–3909.
- [53] L. Yang, et al., [18F] AIF-NOTA-FAPI-04 PET/CT as a promising tool for imaging fibroblast activation protein in gastrointestinal system cancers: a prospective investigation of comparative analysis with 18F-FDG, *Eur. J. Nucl. Med. Mol. Imaging* 50 (13) (2023) 4051–4063.
- [54] M. Polack, et al., Characteristics of tumour stroma in regional lymph node metastases in colorectal cancer patients: a theoretical framework for future diagnostic imaging with FAPI PET/CT, *Clin. Transl. Oncol.* (2022).
- [55] Z. Zheng, et al., Intratumor heterogeneity: a new perspective on colorectal cancer research, *Cancer Med* 9 (20) (2020) 7637–7645.
- [56] Y. Mori, et al., FAPI PET: fibroblast activation protein inhibitor use in oncologic and nononcologic disease, *Radiology* 306 (2) (2023) e220749.
- [57] S.J.D. Temmink, et al., Watch and wait after neoadjuvant treatment in rectal cancer: comparison of outcomes in patients with and without a complete response at first reassessment in the International Watch & wait Database (IWWD), *Br. J. Surg* 110 (6) (2023) 676–684.
- [58] R.R. Bahadoer, et al., Short-course radiotherapy followed by chemotherapy before total mesorectal excision (TME) versus preoperative chemoradiotherapy, TME, and optimal adjuvant chemotherapy in locally advanced rectal cancer (RAPIDO): a randomised, open-label, phase 3 trial, *Lancet Oncol.* 22 (1) (2021) 29–42.
- [59] L. Chen, et al., 68Ga]Ga-FAPI-04 PET/CT on assessing Crohn's disease intestinal lesions, *Eur. J. Nucl. Med. Mol. Imaging* 50 (5) (2023) 1360–1370.
- [60] M. Hotta, et al., Non-oncologic incidental uptake on FAPI PET/CT imaging, *Br. J. Radiol* 96 (1142) (2023) 20220463.
- [61] T. Langbein, W.A. Weber, M. Eiber, Future of Theranostics: an outlook on precision oncology in nuclear medicine, *J. Nucl. Med* 60 (Suppl 2) (2019) 13s–19s.
- [62] D. Ohlund, E. Elyada, D. Tuveson, Fibroblast heterogeneity in the cancer wound, *J. Exp. Med* 211 (8) (2014) 1503–1523.
- [63] Y. Chen, K.M. McAndrews, R. Kalluri, Clinical and therapeutic relevance of cancer-associated fibroblasts, *Nat. Rev. Clin. Oncol* 18 (12) (2021) 792–804.
- [64] D. Yang, et al., Cancer-associated fibroblasts: from basic science to anticancer therapy, *Exp. Mol. Med* 55 (7) (2023) 1322–1332.
- [65] Z. Kou, et al., Heterogeneity of primary and metastatic CAFs: from differential treatment outcomes to treatment opportunities (Review), *Int. J. Oncol* 64 (5) (2024).
- [66] F. Pelon, et al., Cancer-associated fibroblast heterogeneity in axillary lymph nodes drives metastases in breast cancer through complementary mechanisms, *Nat. Commun* 11 (1) (2020) 404.
- [67] S. Abudukelimu, N. de Miranda, L. Hawinkels, Fibroblasts in orchestrating colorectal tumorigenesis and progression, *Cell Mol. Gastroenterol. Hepatol* 17 (5) (2024) 821–826.
- [68] D.K. Meyerholz, A.P. Beck, Principles and approaches for reproducible scoring of tissue stains in research, *Lab. Invest* 98 (7) (2018) 844–855.
- [69] D.K. Meyerholz, A.P. Beck, Fundamental concepts for semiquantitative tissue scoring in translational research, *ILAR. J* 59 (1) (2018) 13–17.
- [70] M.A. Smit, et al., Deep learning based tumor-stroma ratio scoring in colon cancer correlates with microscopic assessment, *J. Pathol. Inf.* 14 (2023) 100191.